

Skin Manifestations of Systemic Disease

Kara N. Roman, MMS, PA-C
Associate Program Director and
Assistant Professor
George Fox University PA Program

Skin, Bones, Hearts and Private Parts Conferences Series 2024

Learning Objectives

- Recognize common dermatologic conditions associated with systemic disease.
- Use dermatologic findings to assist in the diagnosis of systemic disease.
- Provide appropriate patient education regarding the relevance of dermatologic findings as the manifestation of systemic disease to the patient.
- Offer useful next steps to assist in the diagnosis of systemic disease when dermatologic conditions are recognized.

"Mirror, mirror on the wall, why should I pay attention to the skin at all?"

- Early and late signs of systemic diseases
- Complications of a disease or its treatment
- Reflection of internal conditions
 - Can reveal the secrets of all other body systems
 - Pulmonary
 - CV
 - GI
 - Renal
 - MS/Rheumatologic
 - Endocrine
 - Nervous
 - Internal malignancies



Pulmonary System

Cyanosis

Clubbing - hypertrophic osteoarthropathy

• One of the oldest signs in clinical medicine, first described by

Hippocrates in 460 BC

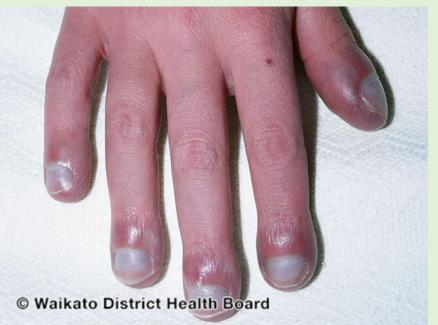

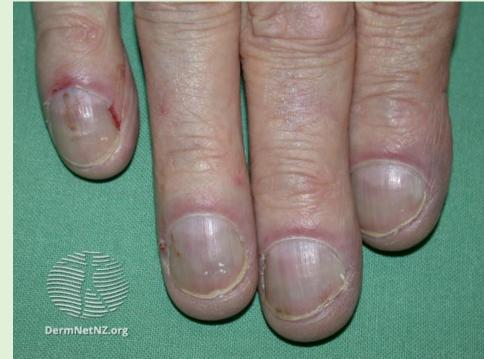

Pulmonary Conditions with Skin Findings

- Sarcoidosis
- Lung cancer
- Interstitial lung disease
- TB
- CF
- Lung abscess, empyema, bronchiectasis
- Mesothelioma

Sarcoidosis

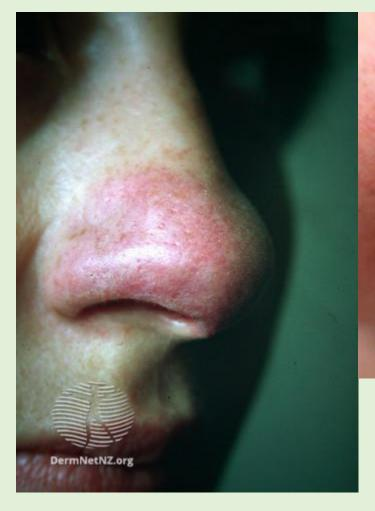

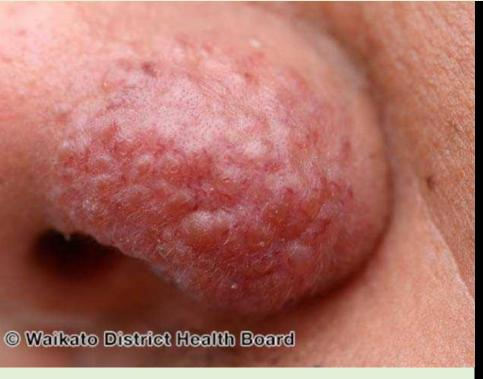

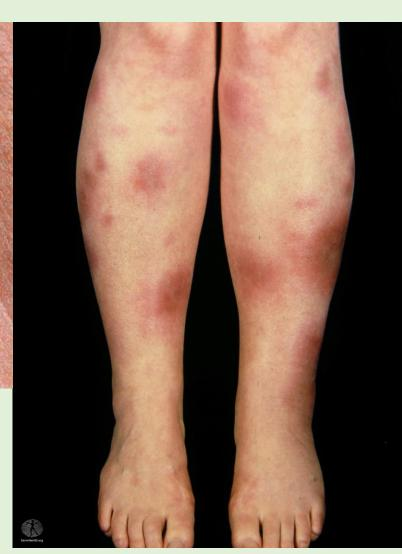

Cardiovascular Disease

- Congestive heart failure
- Endocarditis
- Rheumatic fever
- Coronary heart disease
- Peripheral vascular disease
- Vascular diseases vasculitis

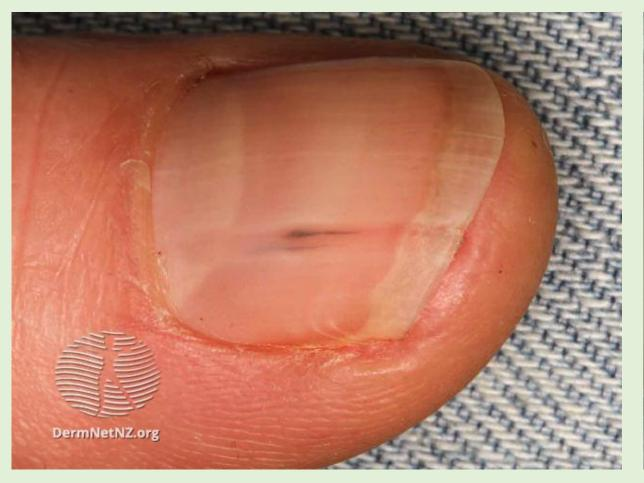

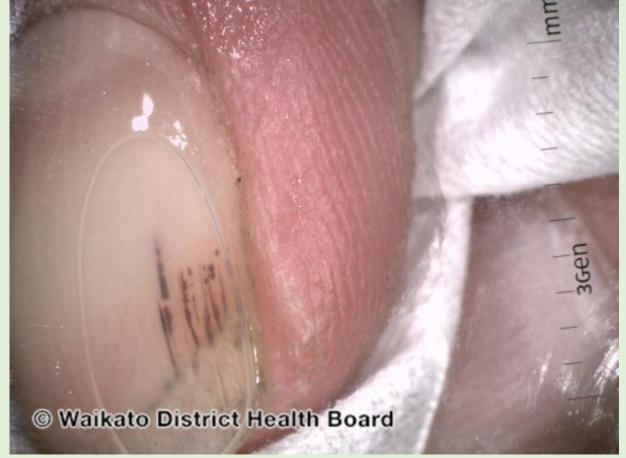

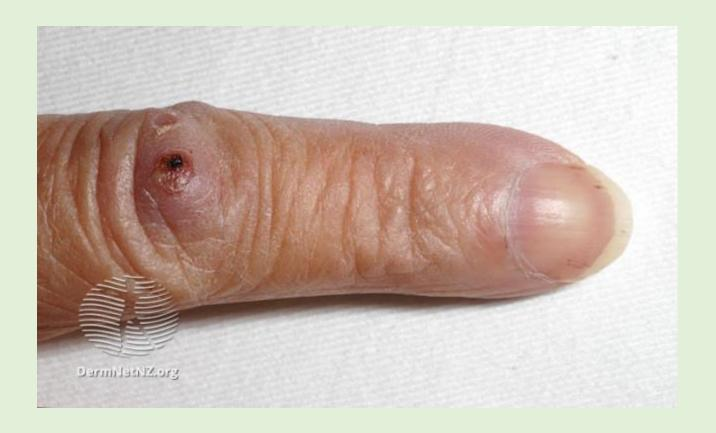

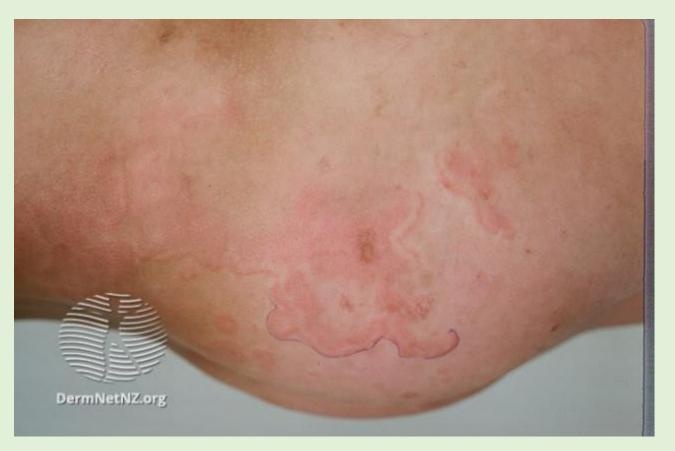

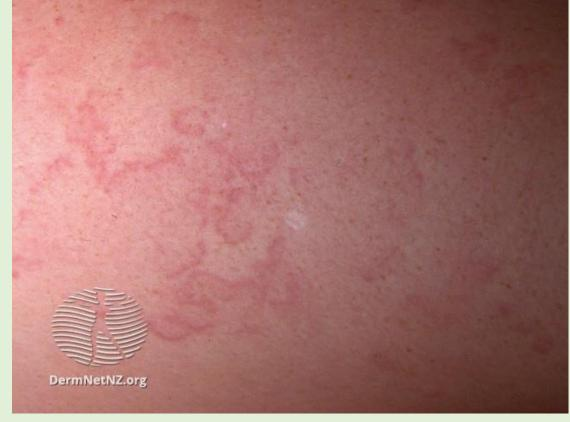

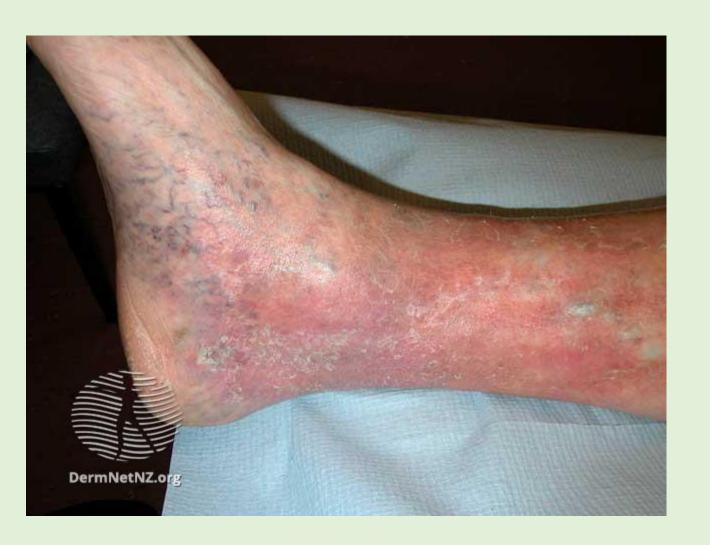

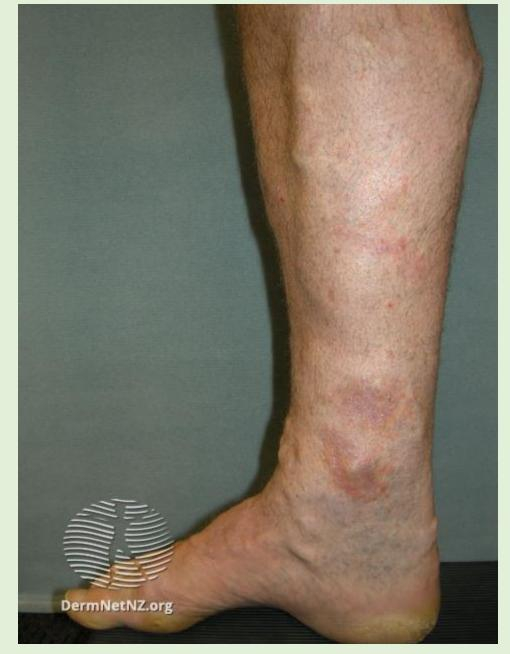

Hematologic Disease

- Anemias
- Polycythemia vera
- Mast cell disease
- Sweet syndrome
- Leukemia cutis, cutaneous B-cell lymphoma: mycosis fungoides

Koilonychia

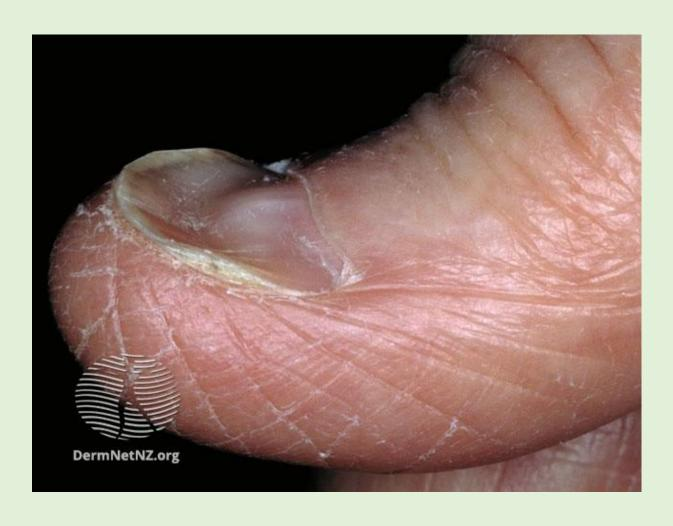

Livedo reticularis Acrocyanosis

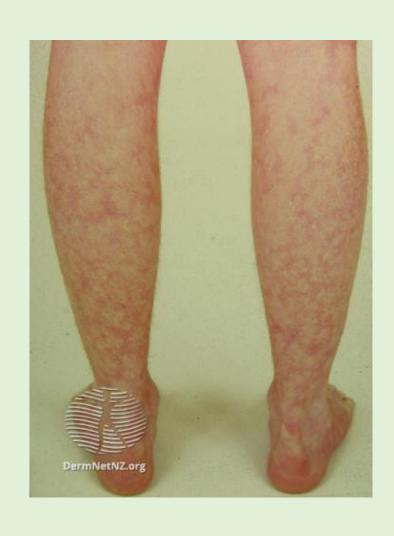

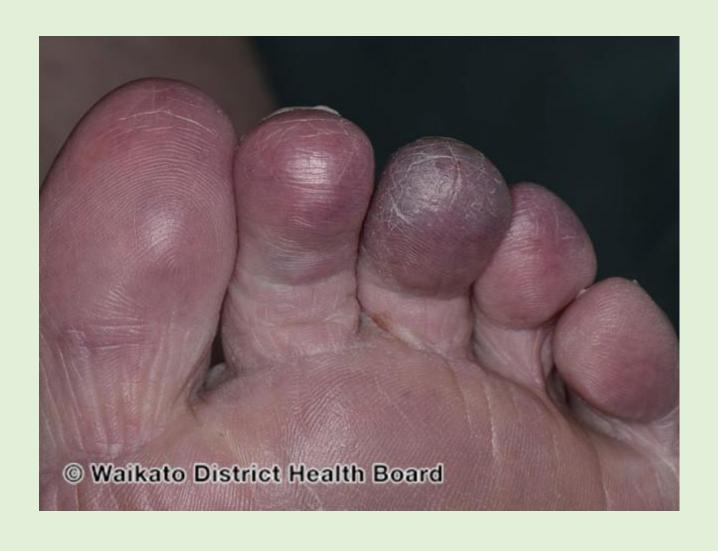

Mast cell disease

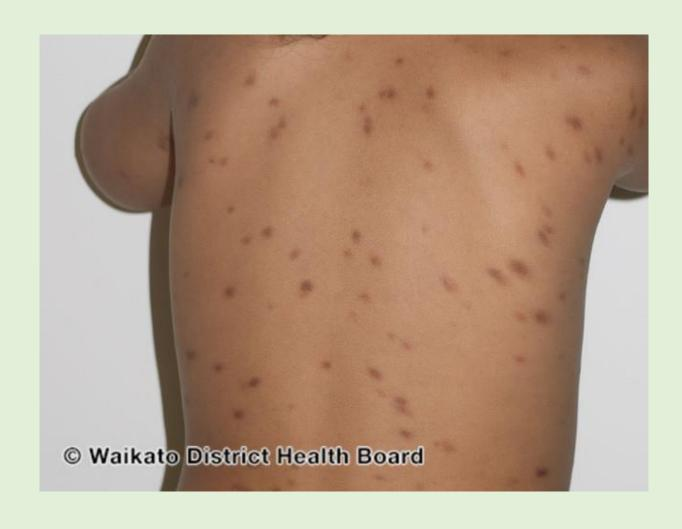

Sweet syndrome

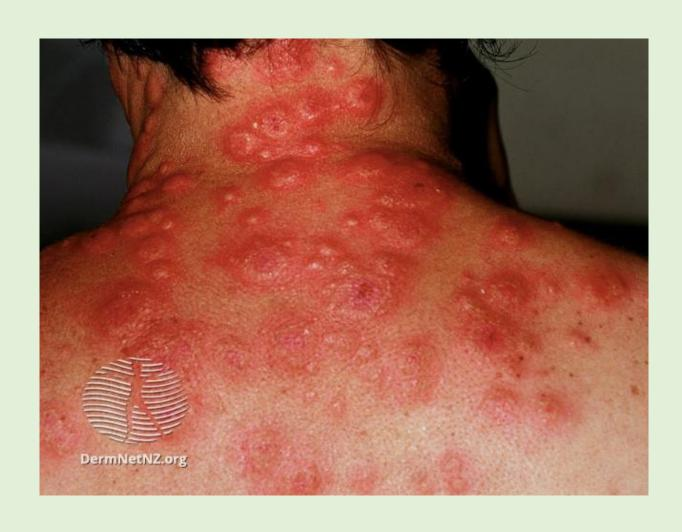

Mycosis fungoides

Cutaneous B cell Lymphoma

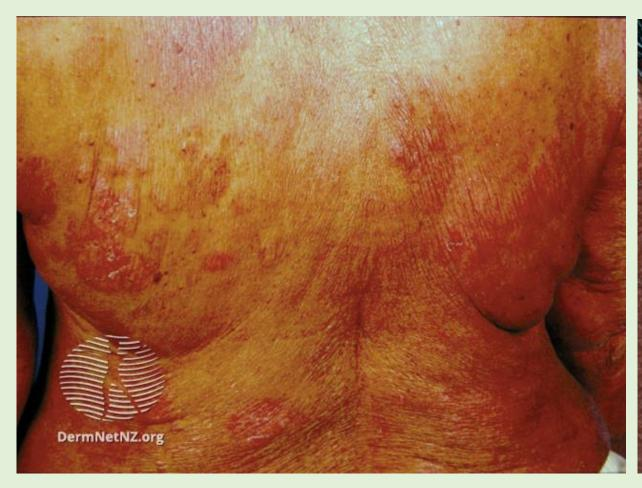

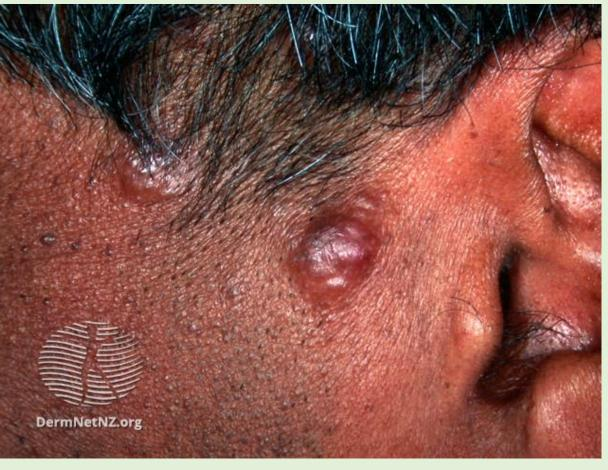

Connective Tissue/Rheumatologic Disease

- Systemic lupus erythematosus
- Scleroderma/CREST syndrome
- Dermatomyositis
- Rheumatoid arthritis
- Raynaud phenomenon
- Sjogren syndrome

Systemic Lupus Erythematosus

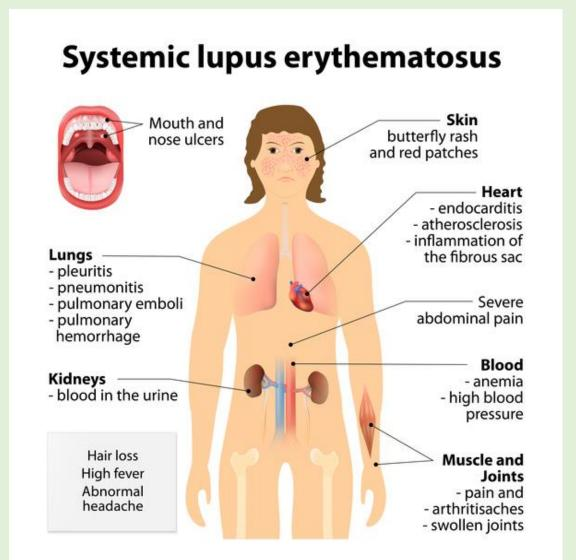

Credit: Designua/Shutterstock.com

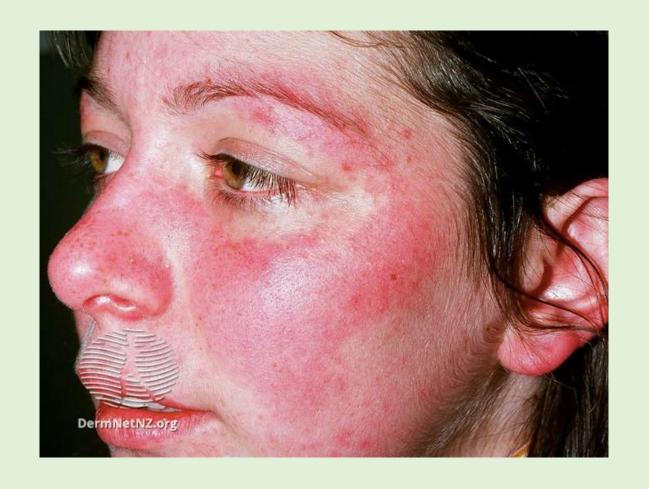

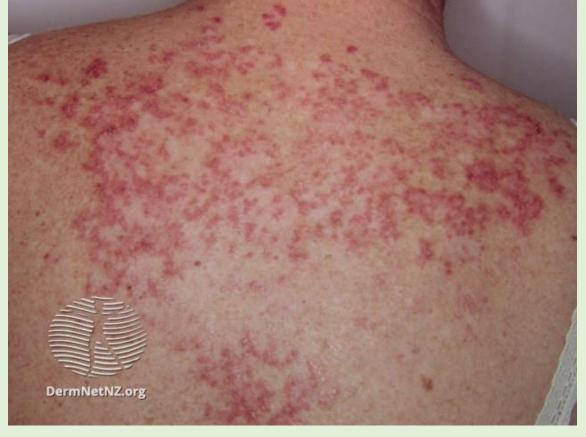

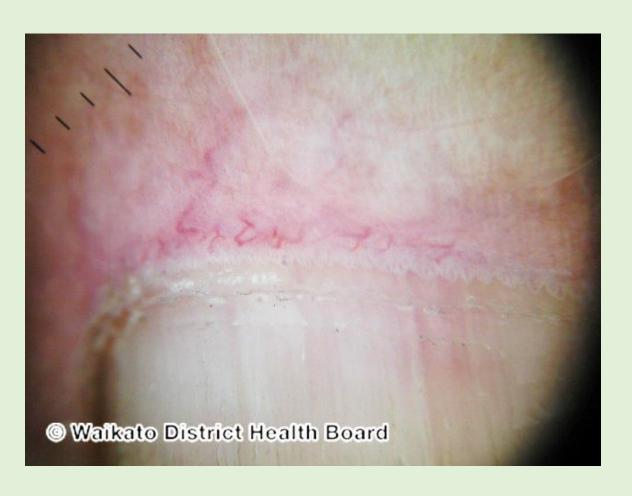

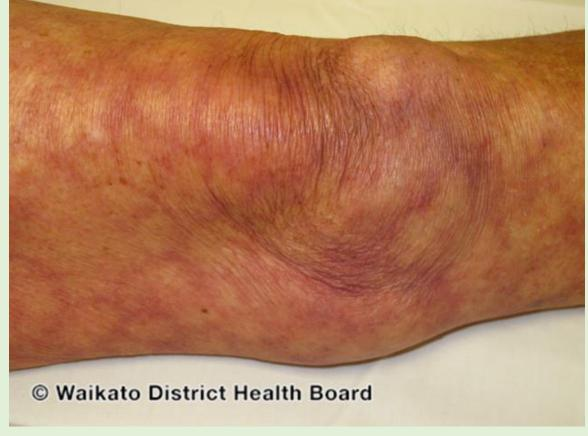

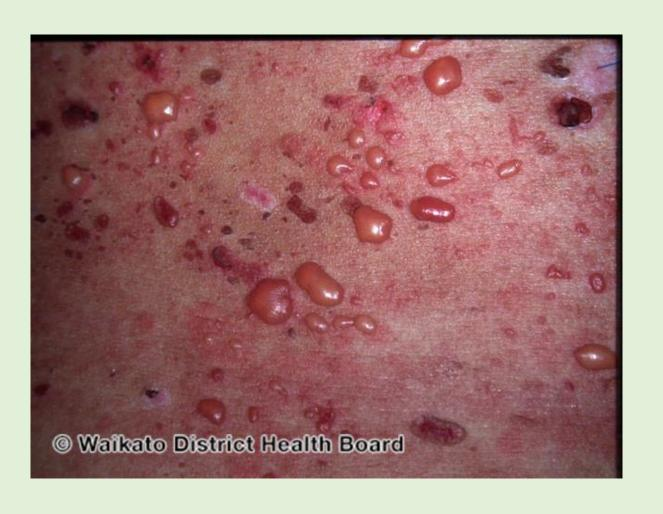

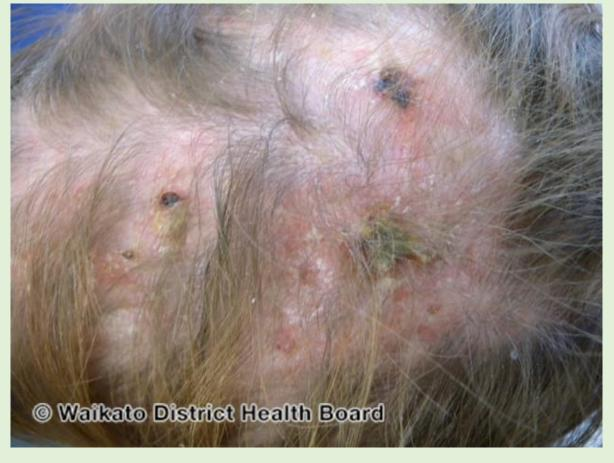

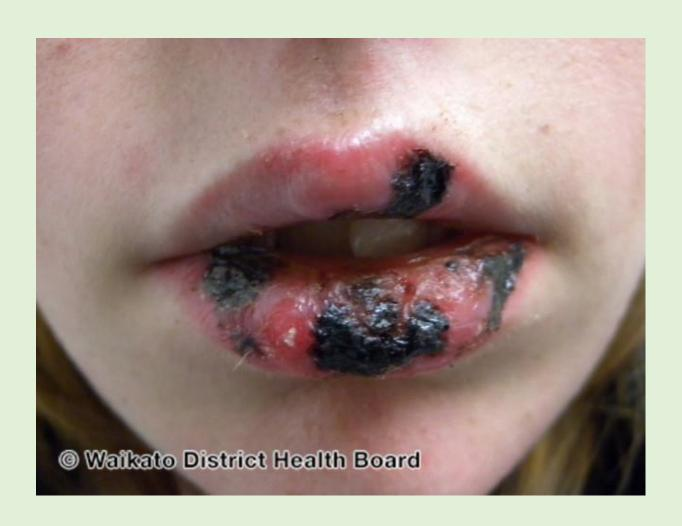

Systemic Lupus Erythematosus

- Young to middle-age women
- Skin involvement in 80%
- American College of Rheumatology criteria for diagnosis
 - 4 criteria including at least one clinical criterion and one immunological
 - Biopsy-proven lupus nephritis and ANA or anti-ds-DNA antibodies
- Can be drug-induced
 - Procainamide, hydralazine, isoniazid

SLE Laboratory Findings

- Antinuclear antibodies (ANA) +
- Anti-dsDNA +, anti-Sm antibodies
- False positive VDRL
- Anemia, leukopenia, thrombocytopenia, low complement, urinary findings
- Lupus band test

SLE Treatment

- Sunscreen
- Antimalarials gold standard
 - Hydroxychloroquine
- Topical, intralesional, systemic steroids
- Other immunosuppressives
 - Methotrexate
 - Biologic therapies
- Treat secondary infections
- Most common cause of death renal and CNS

Scleroderma

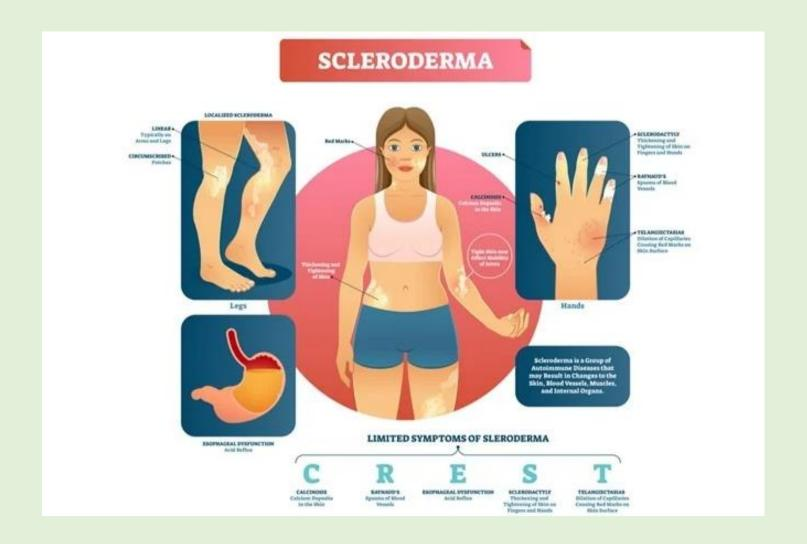

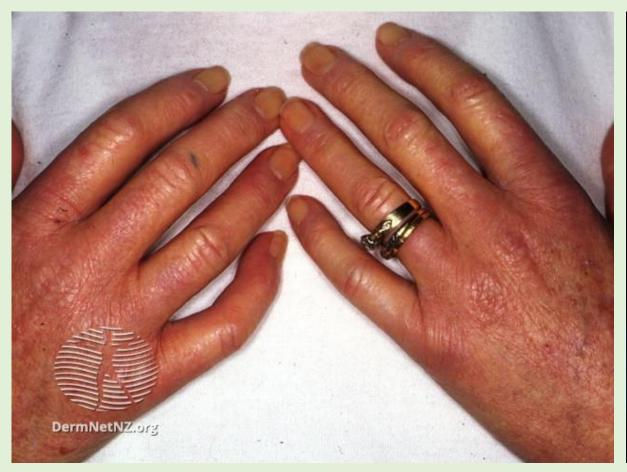

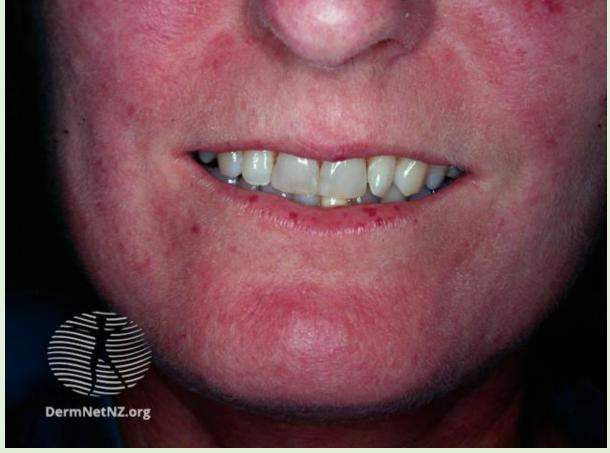

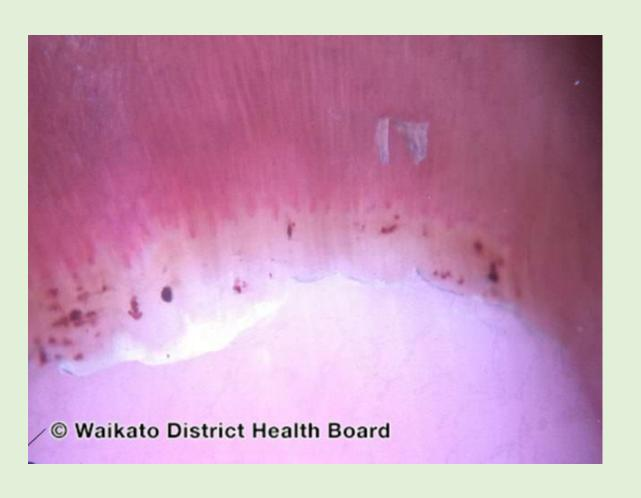

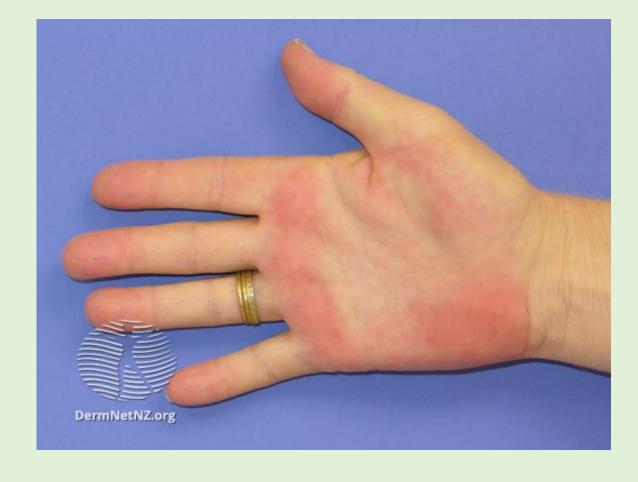

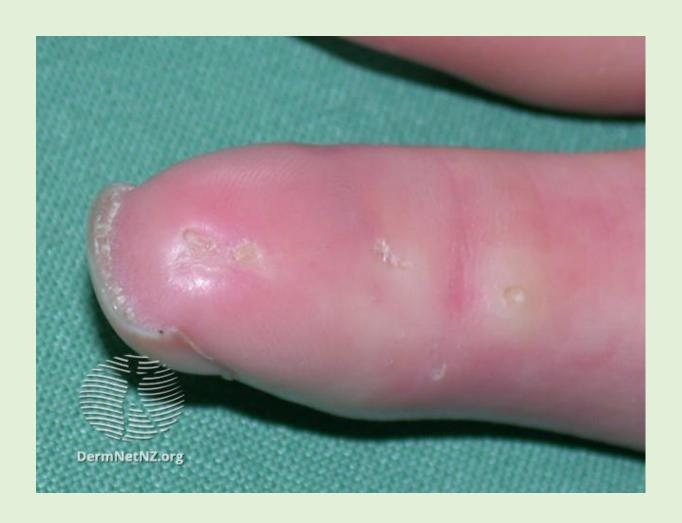

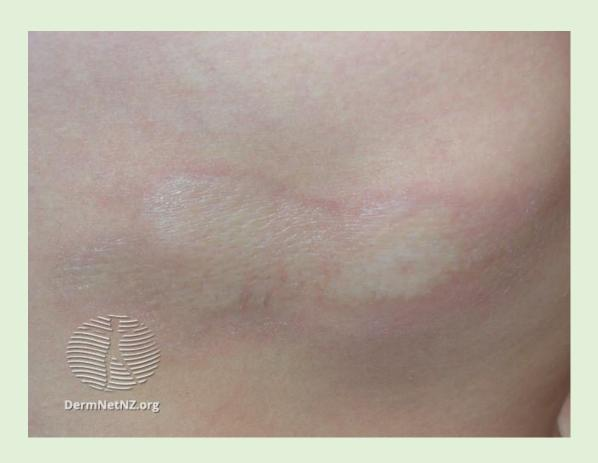

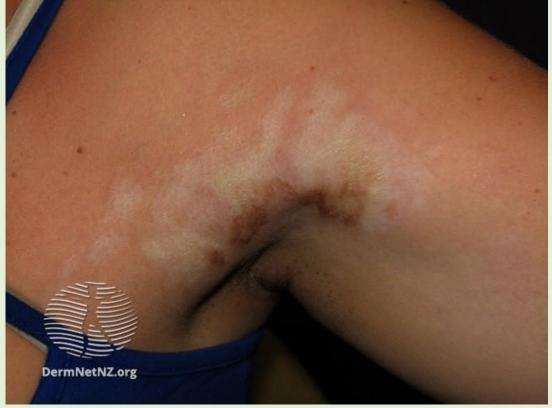

Systemic Sclerosis/Scleroderma

- Limited cutaneous (formerly CREST) to severe systemic
- Morphea
 - Localized scleroderma atrophic scar with dyspigmentation
 - Smooth, hard, somewhat depressed, yellowish white or ivory-colored lesions
 - Common on trunk
- Acrosclerosis
 - Sclerodactyly tight skin over hands, digits
 - Sclerosis of skin
 - Poikiloderma
 - Telangiectatic mats
 - Calcinosis cutis
- Systemic findings abnormal esophageal motility, pulmonary fibrosis, renal disease

Dermatomyositis

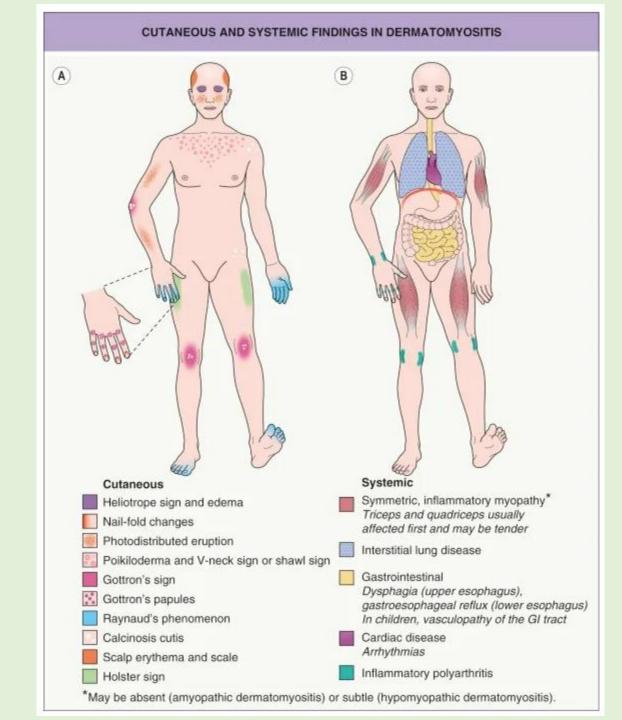

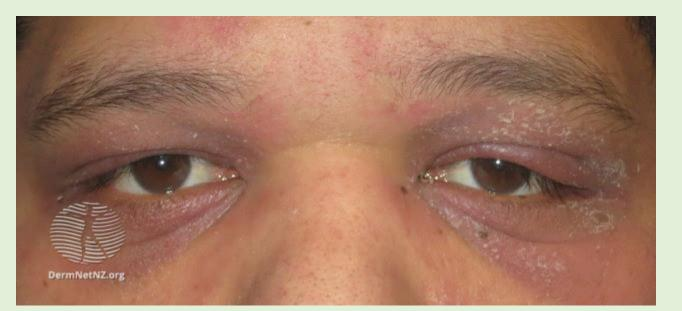

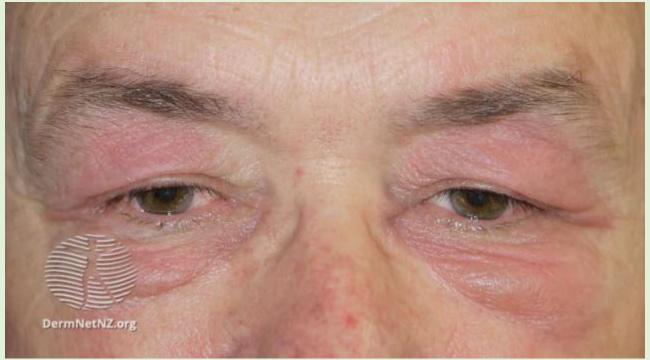

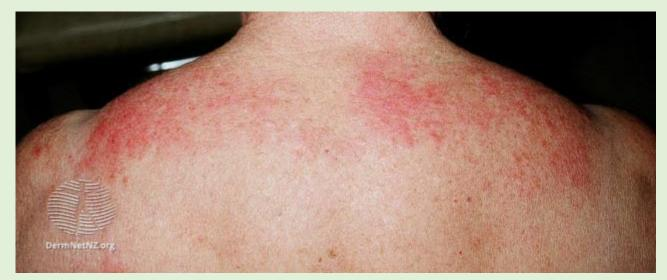

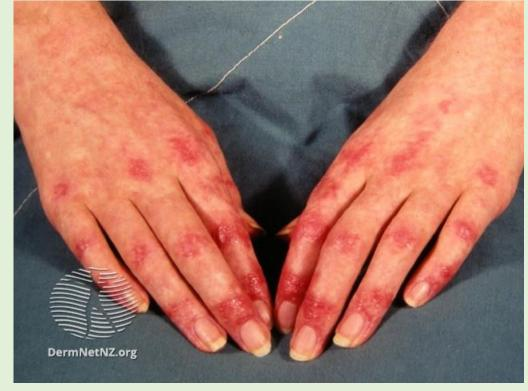

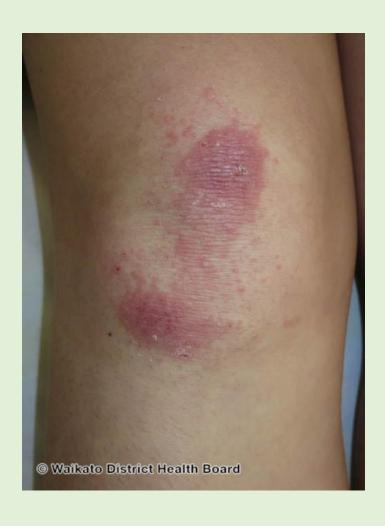

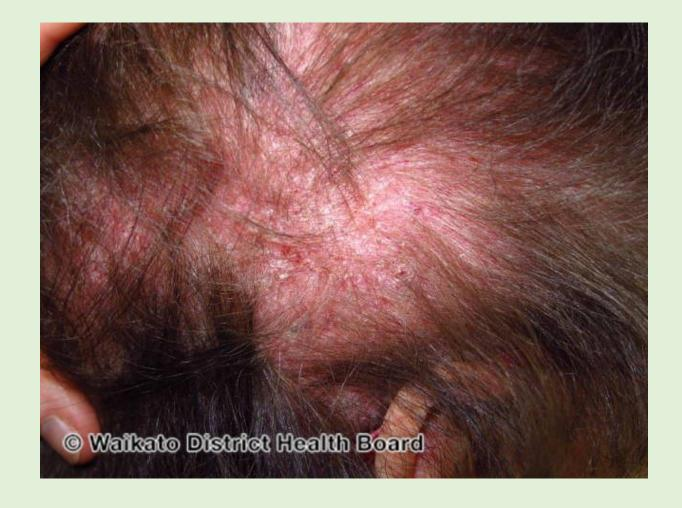

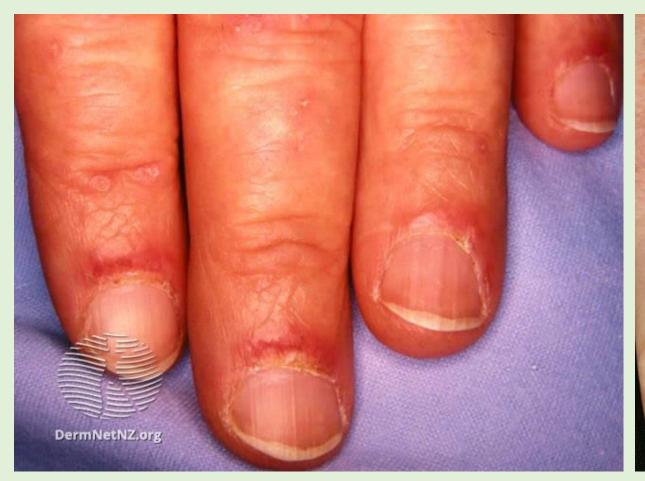

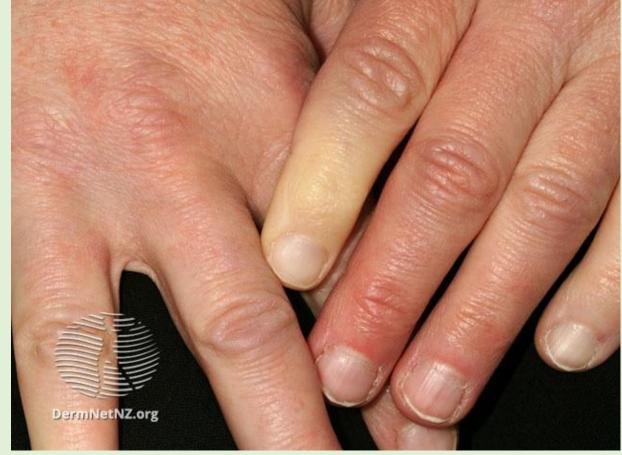

Rheumatoid Arthritis

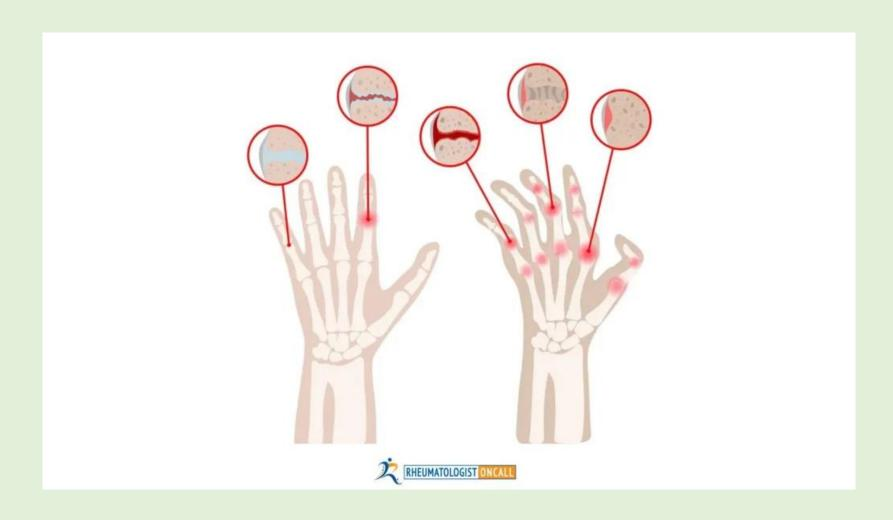

Source: https://rheumatologistoncall.com/2023/10/06/rheumatoid-arthritis-early-signs-and-symptoms/

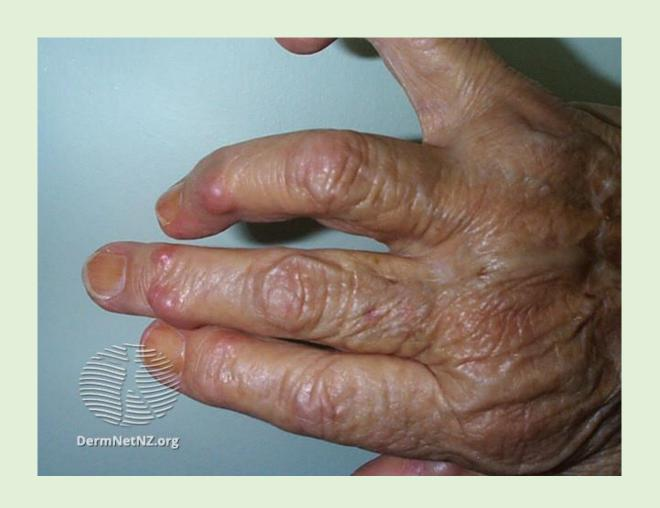

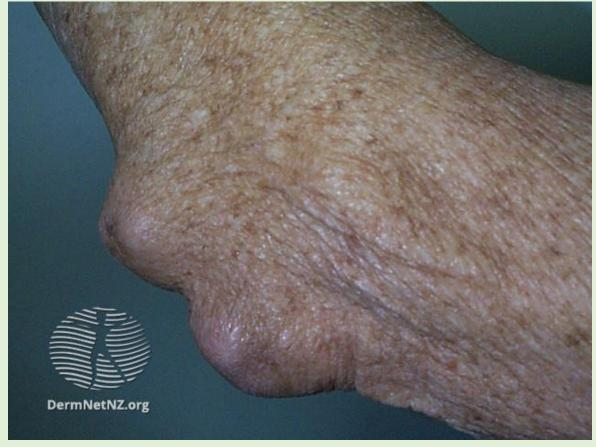

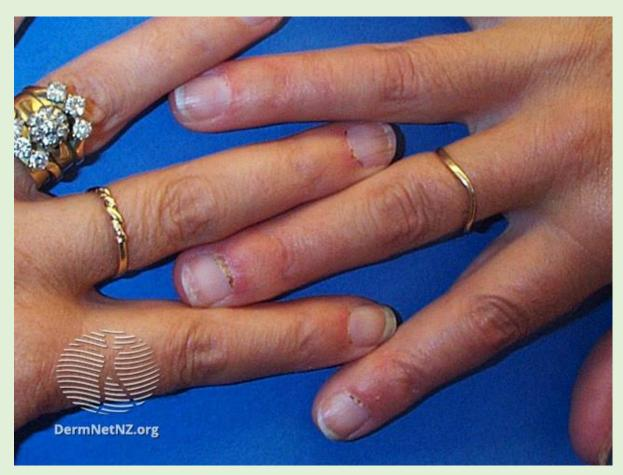

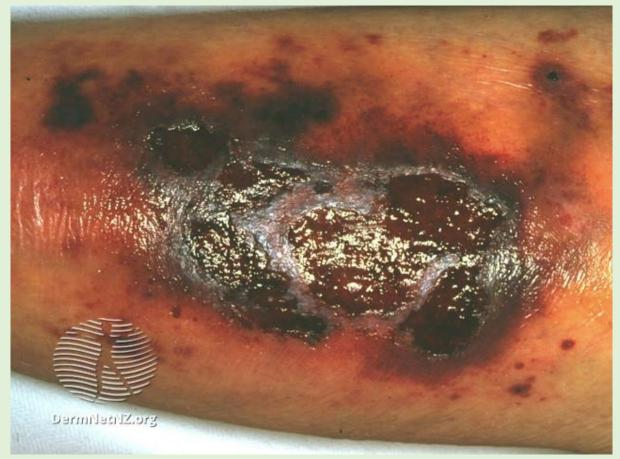

SE of TNF inhibitors – Nummular Eczema and Alopecia Areata

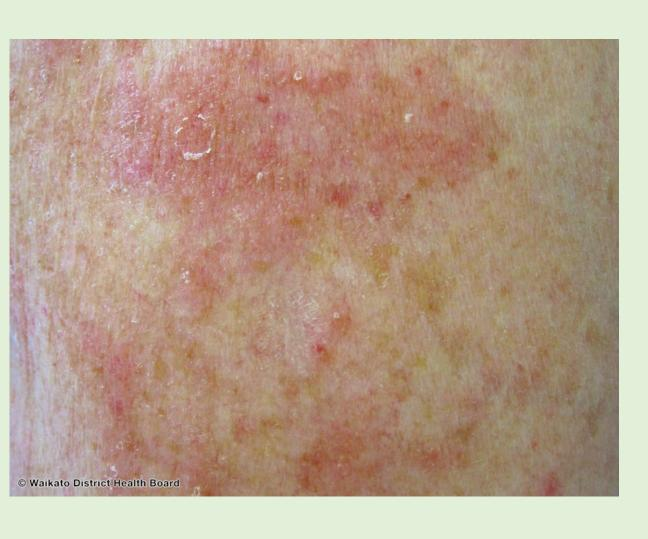

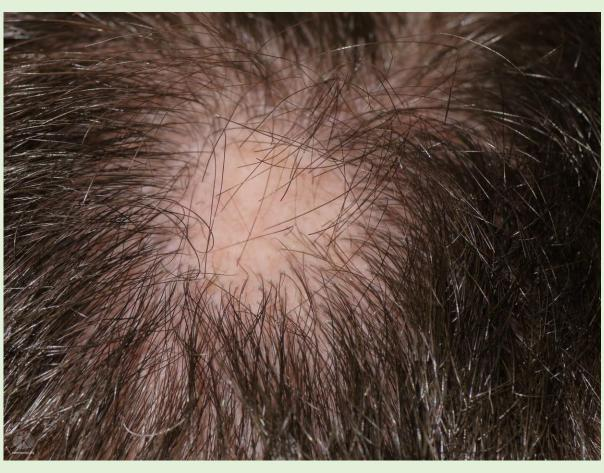

Raynaud Phenomenon

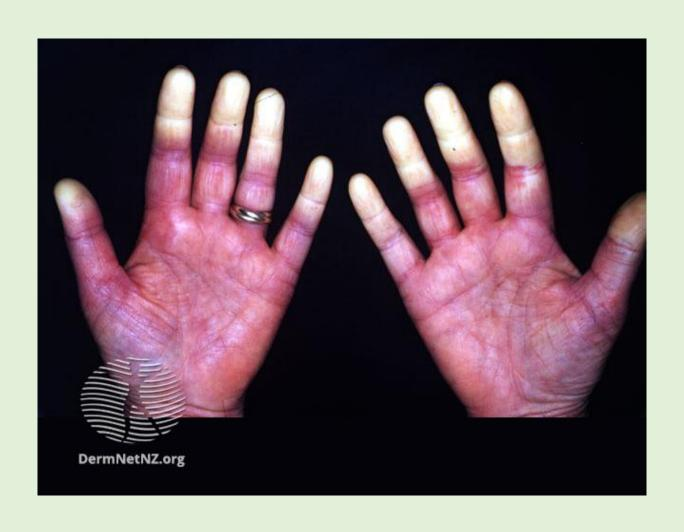

Sjogren Syndrome

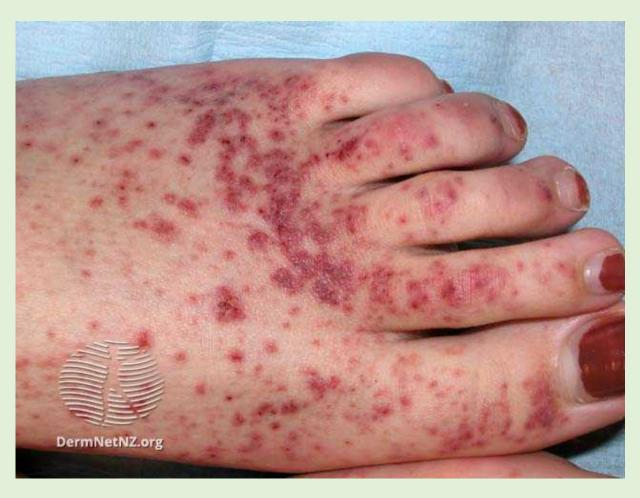

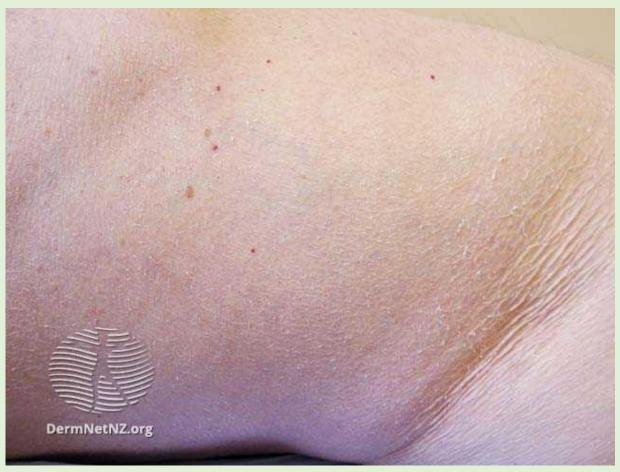

Sjogren Syndrome

- Xerosis
- Small vessel vasculitis
- Urticarial vasculitis
- Livedo reticularis
- Erythema nodosum
- Vitiligo
- Raynaud
- Alopecia

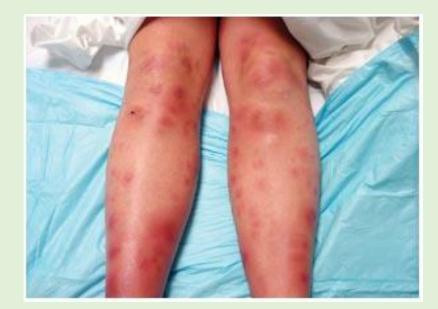

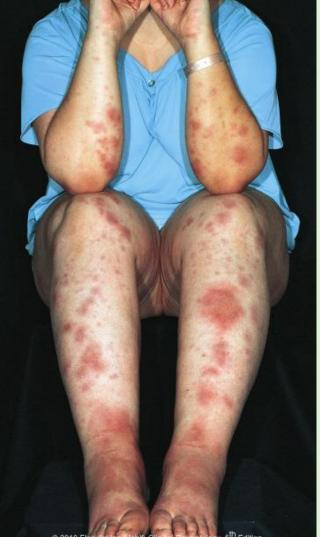

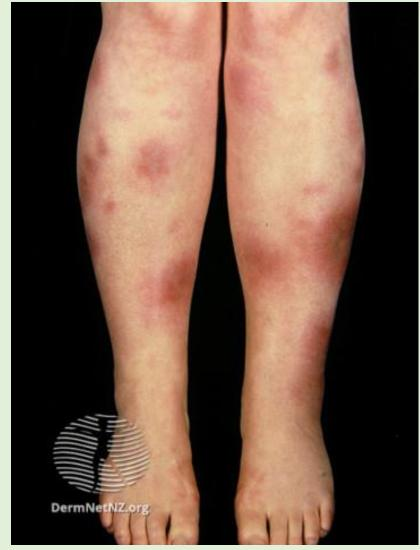

http://www.beltina.org/health-dictionary/erythema-nodosum-symptoms-treatment.html

https://dermnetnz.org/

Metabolic/Endocrine Disease

- Diabetes mellitus
- Thyroid disease
- Polycystic ovarian syndrome
- Dyslipidemia

Diabetic Dermopathy

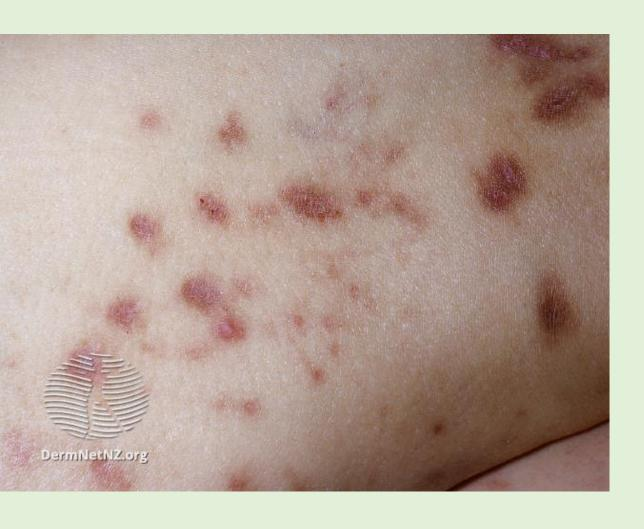

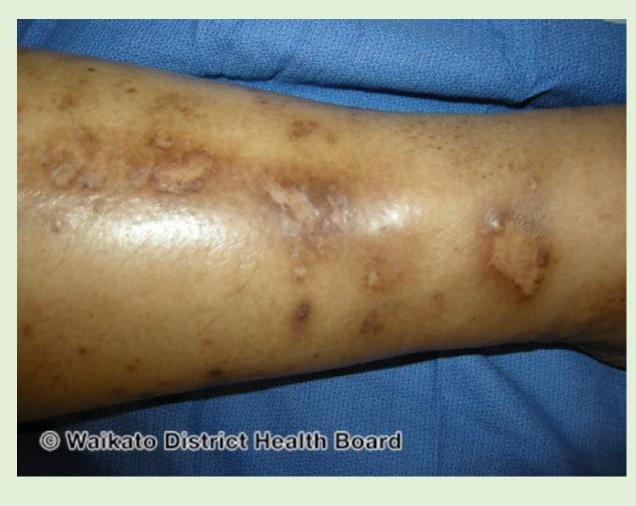

Diabetic Bullae

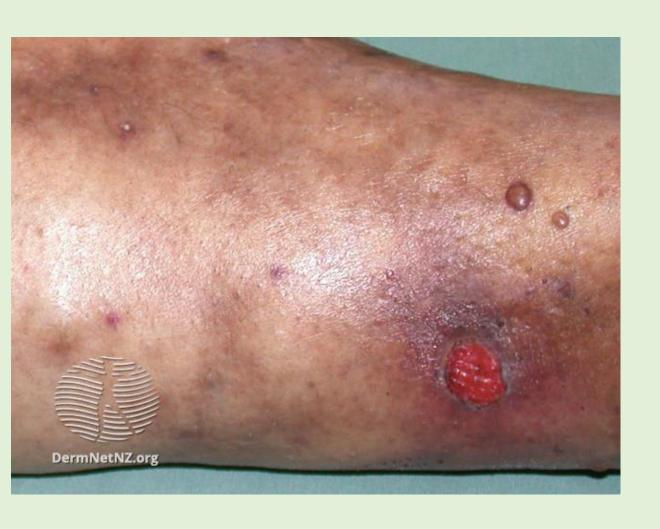

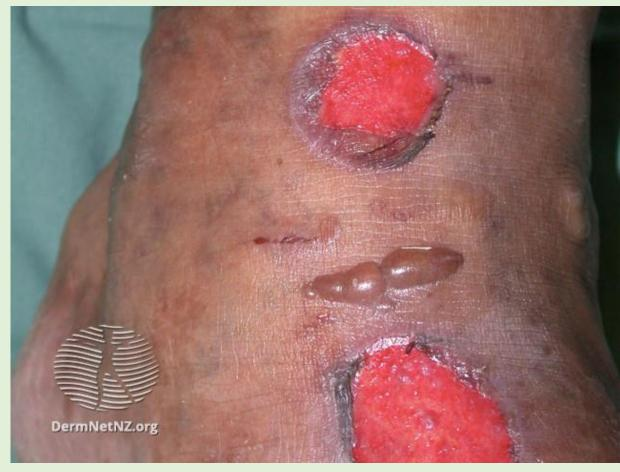

Diabetic Stiff Skin

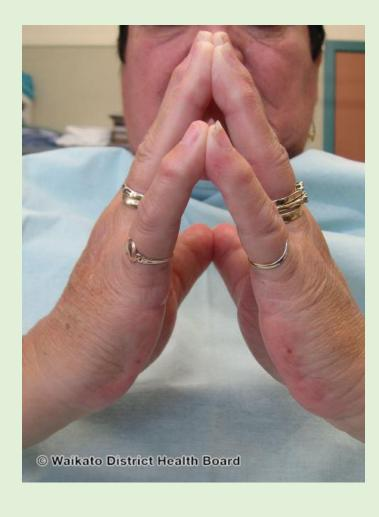

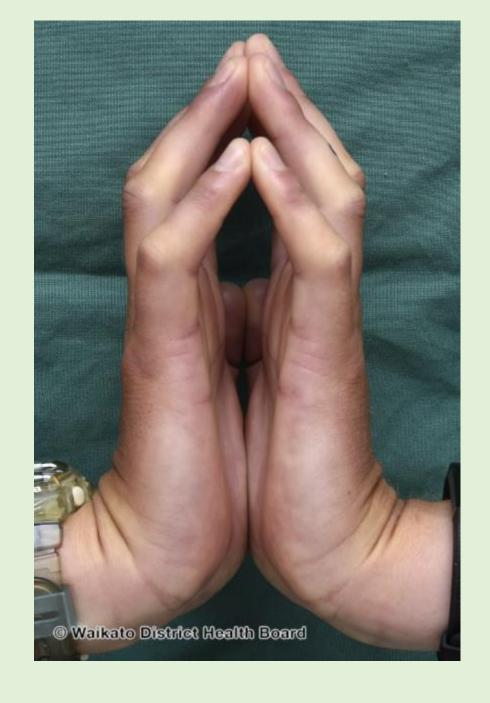

Necrobiosis Lipoidica

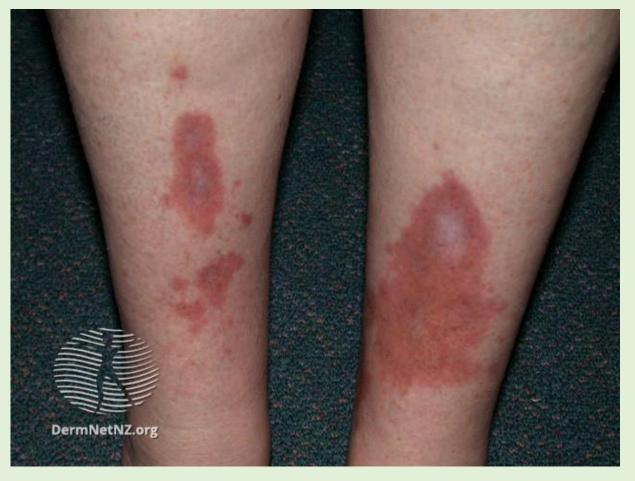

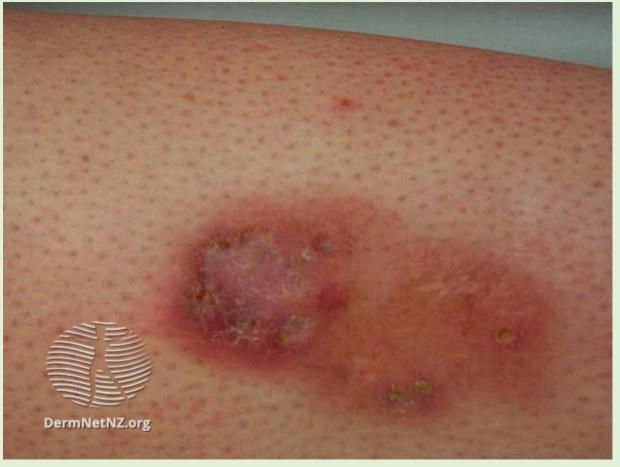

Foot Ulcer

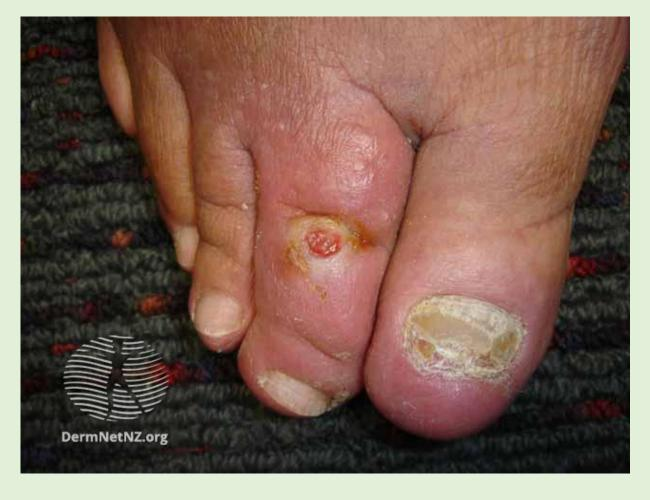

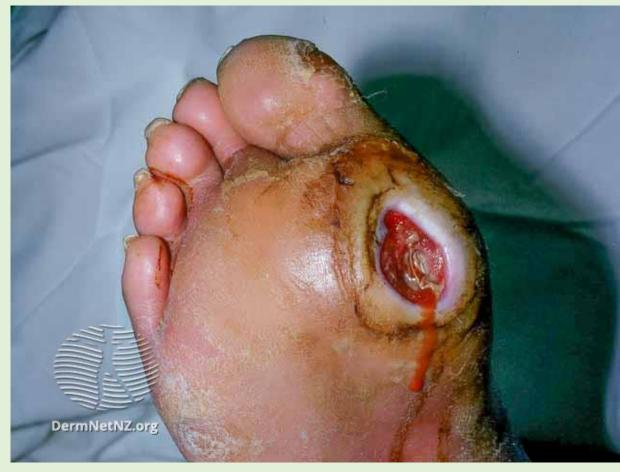

Xanthelasma

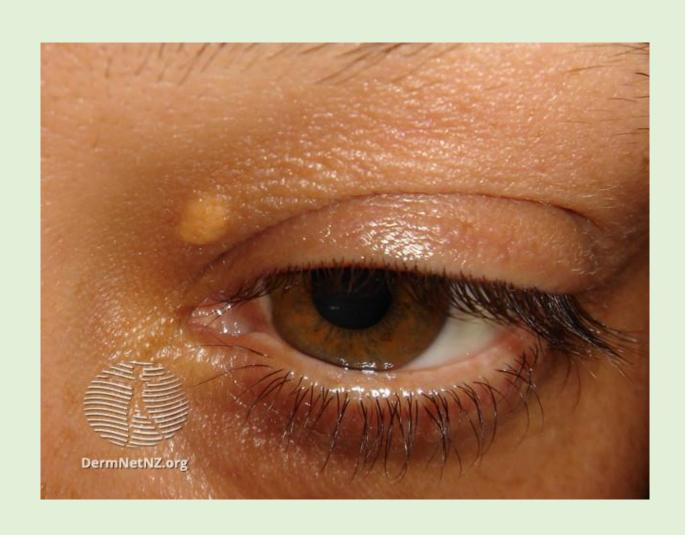

Skin Tags

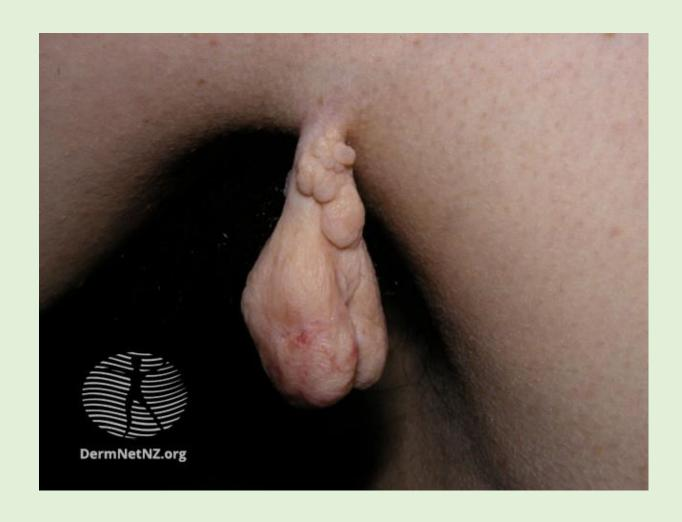

Vitiligo

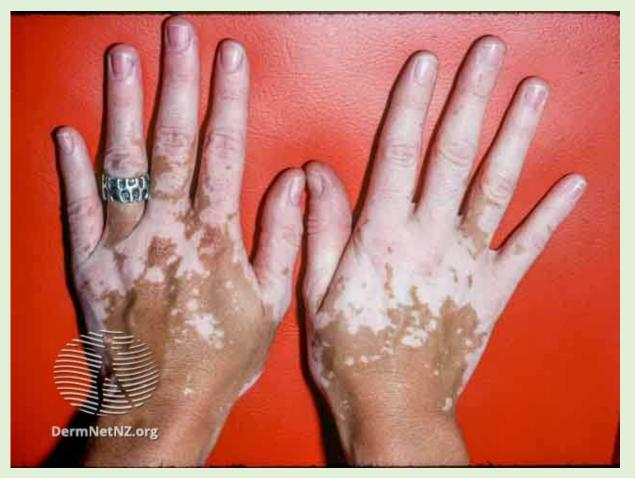

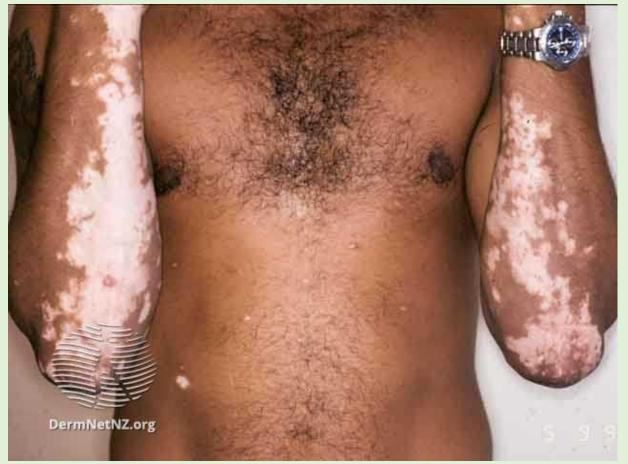

Acanthosis Nigricans

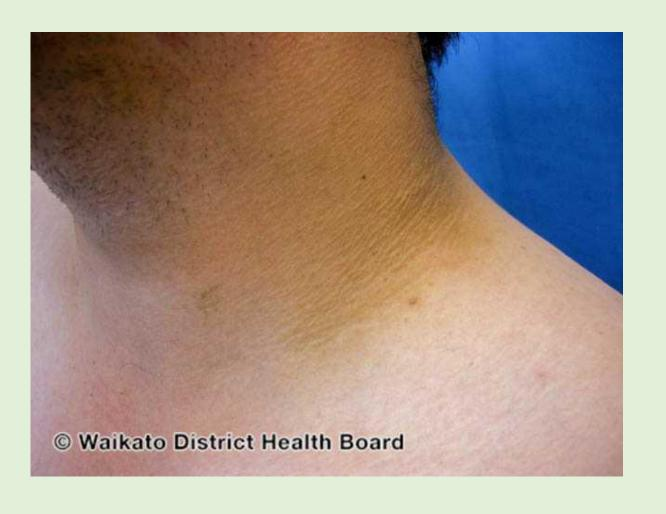

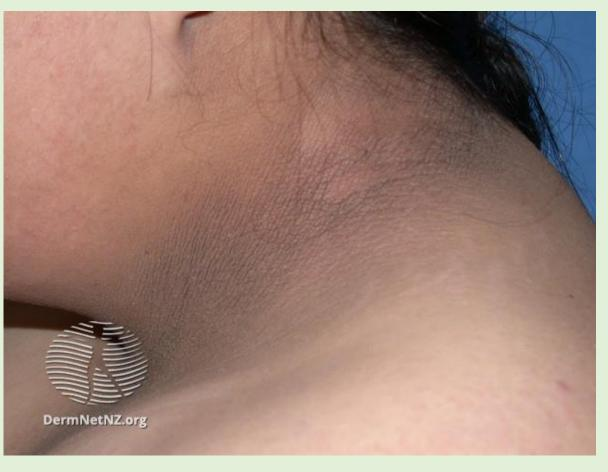

Candidal Intertrigo

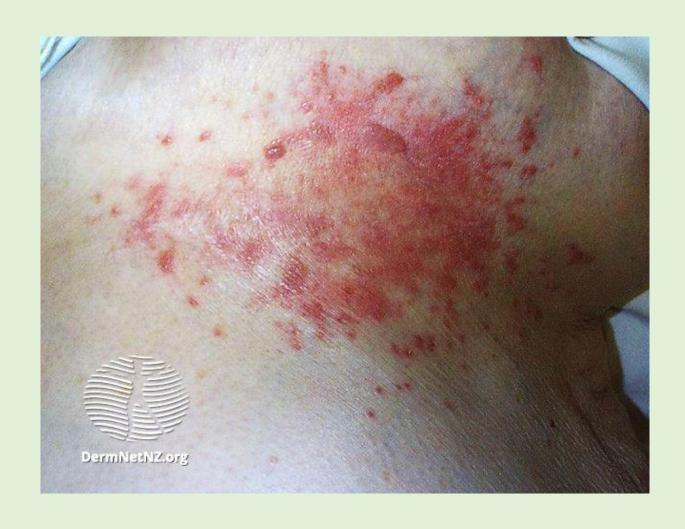

Cellulitis

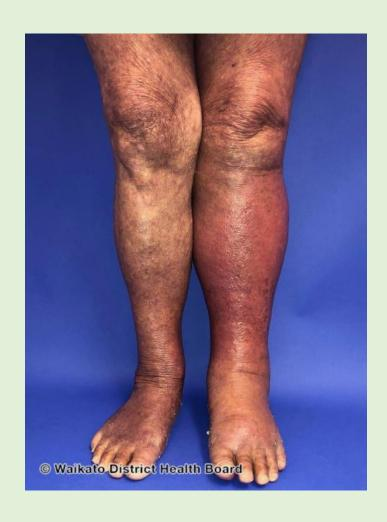

Hypothyroidism

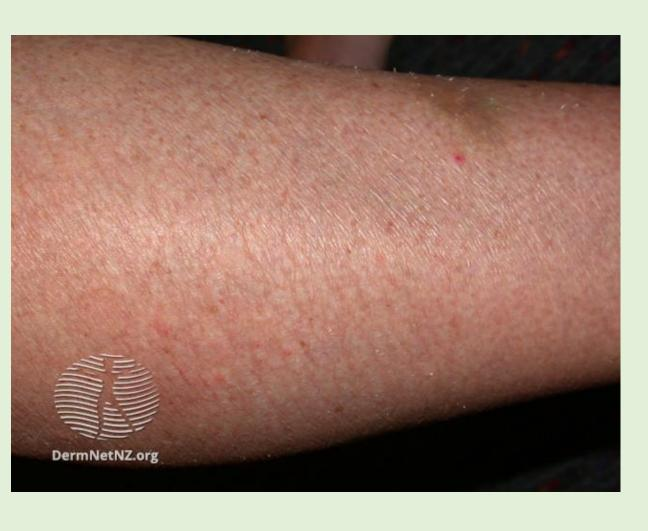

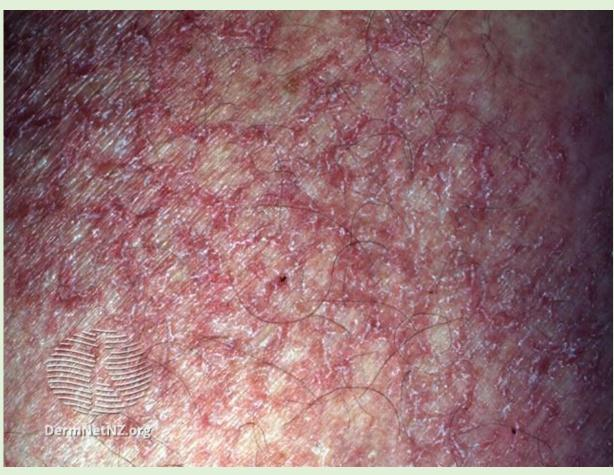

Hypothyroidism

- Sparse and brittle hair, which comes out in handfuls
- Loss of hair in the outer third of eyebrows
- Slow growing, ridged and brittle nails
- Myxedema, resulting in puffy face, eyelids, hands and feet; a presentation of mucinosis
- Delayed wound healing

Myxedema

- Systemic mucinosis
- Caused by a severe lack of thyroid hormone
- Skin is rough and dry
- Facial skin is puffy dull, flat expression
- Macroglossia, broad nose
- Chronic periorbital infiltration
- Carotenemia
- Diffuse hair loss lateral 1/3 of eyebrows
- Onycholysis

Carotenemia

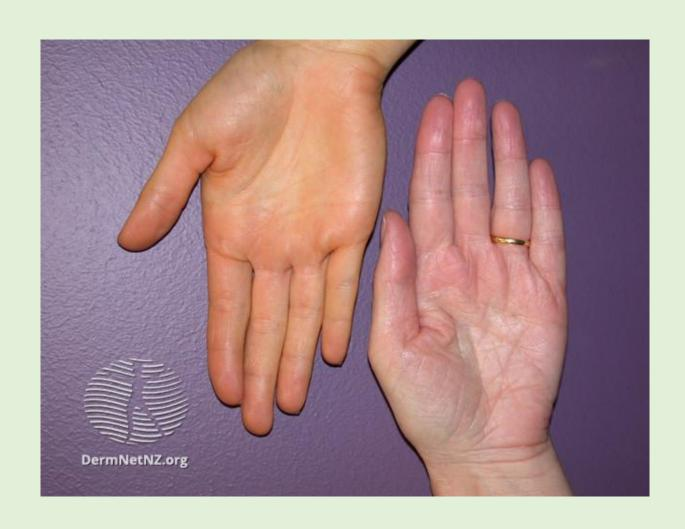

Myxedema

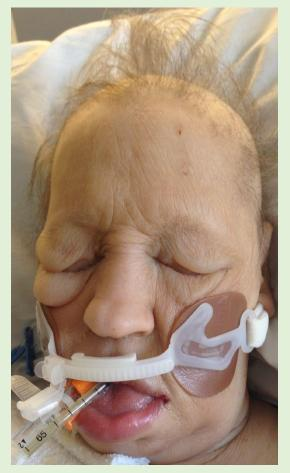

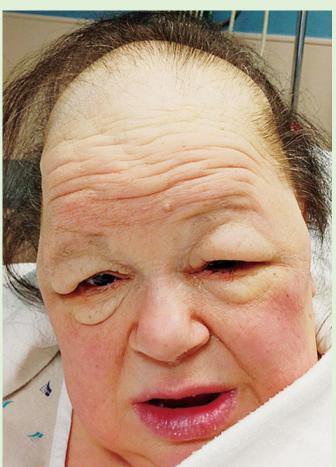

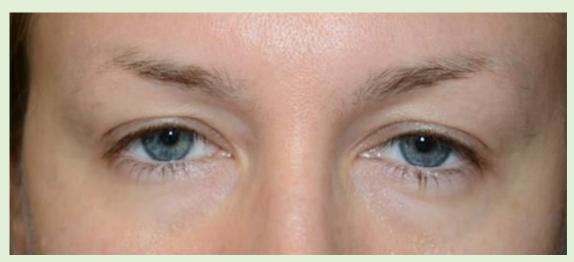

Hyperthyroidism

Thyroacropathy

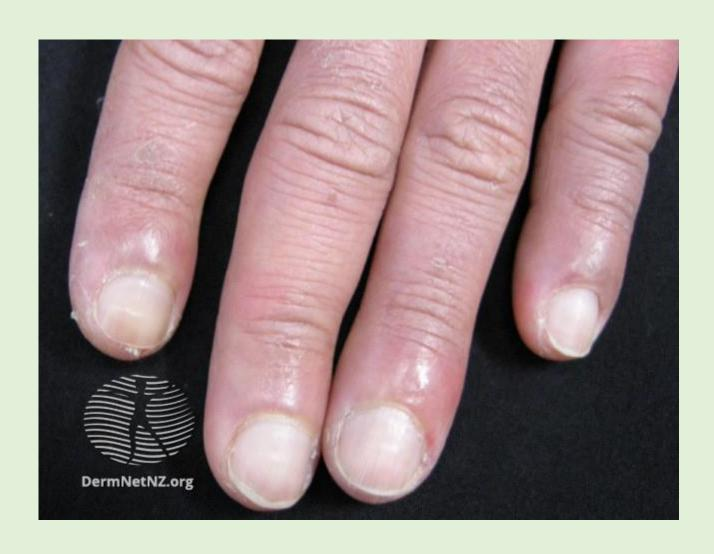

Myxedema

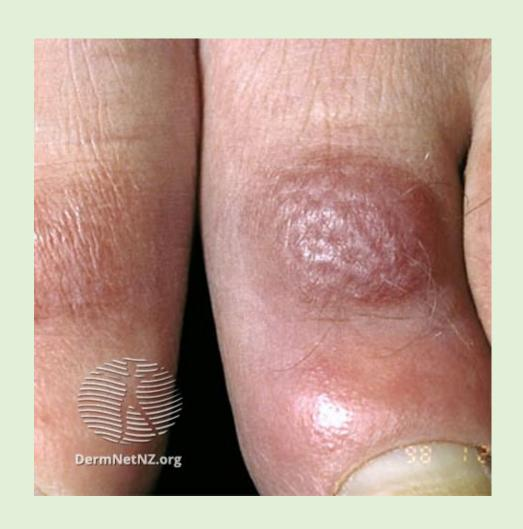

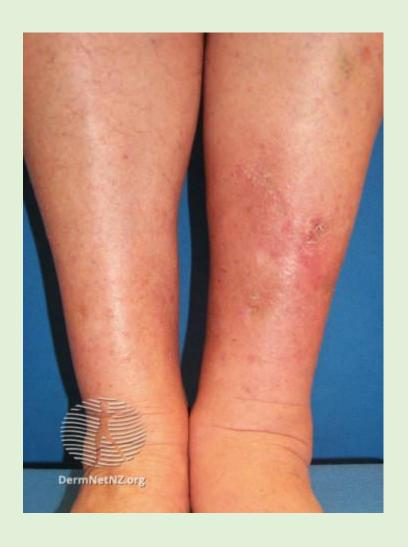

PCOS

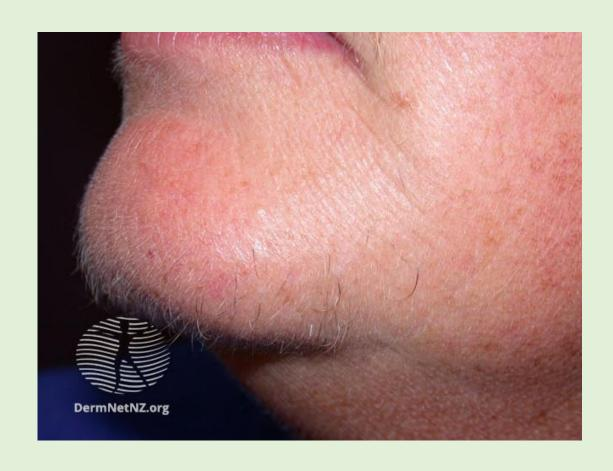

- Acne
- Seborrhea
- Skin tags
- Hidradenitis suppurativa
- Hirsutism

Hidradenitis Suppurativa

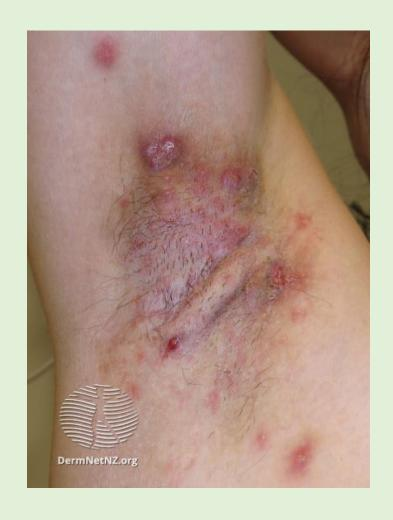

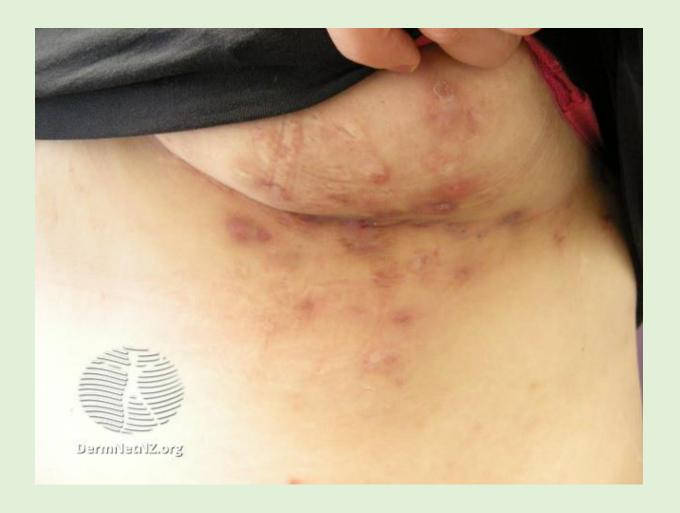

Dyslipidemia

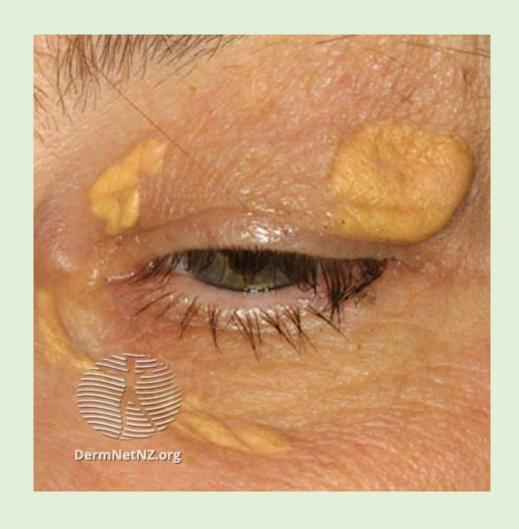

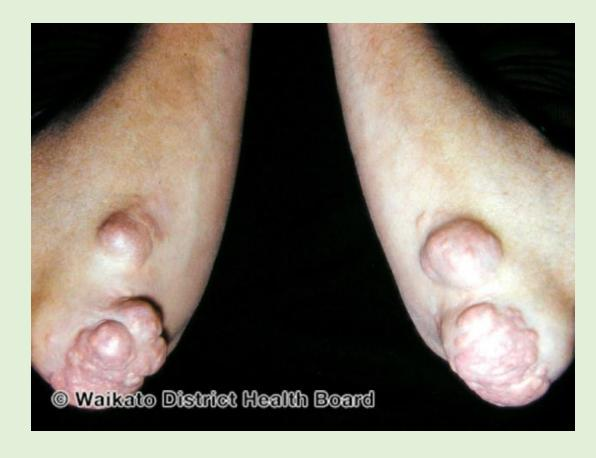

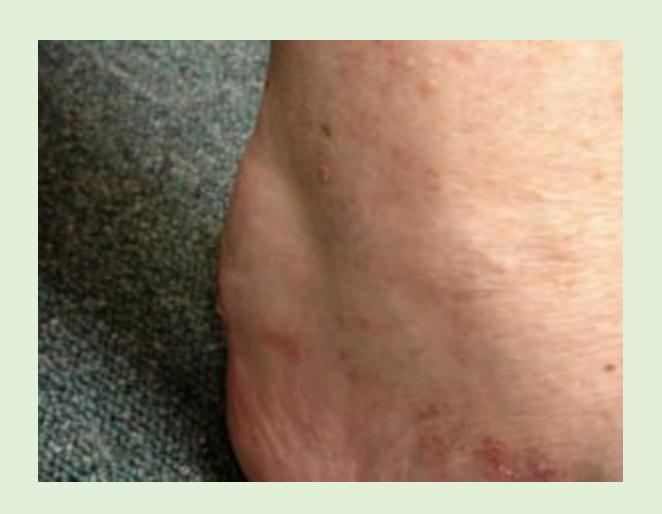

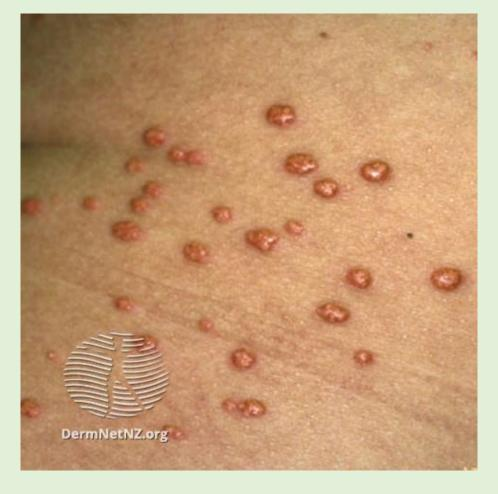

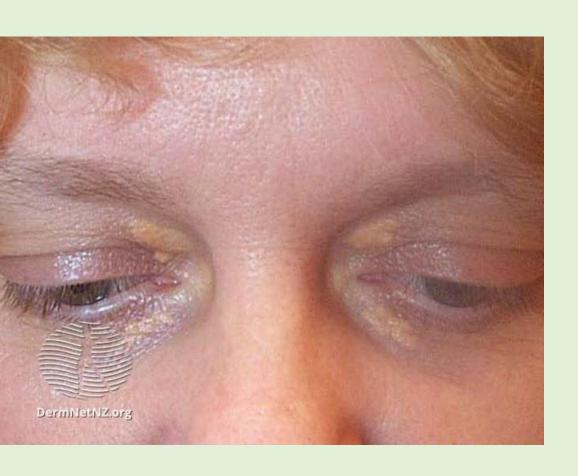

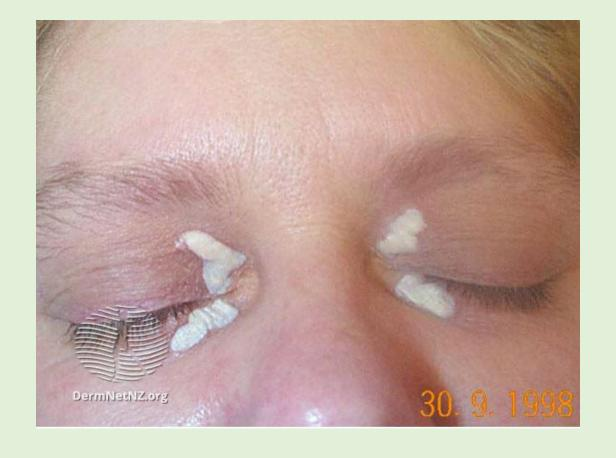

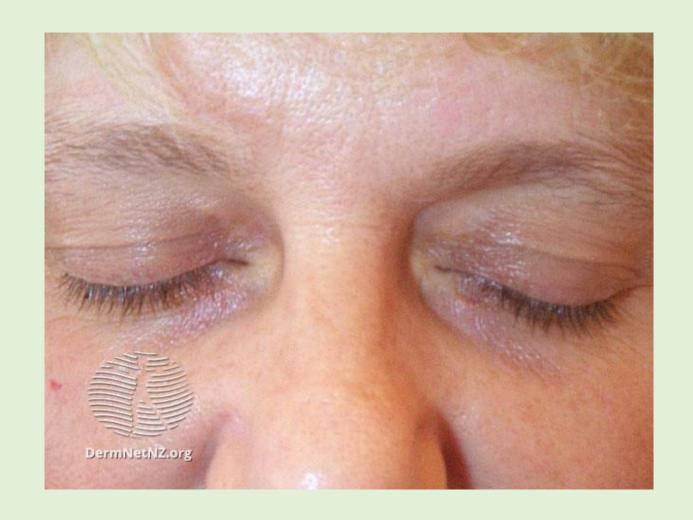

Renal Disease

• ESRD – Perforating dermatosis, calciphylaxis

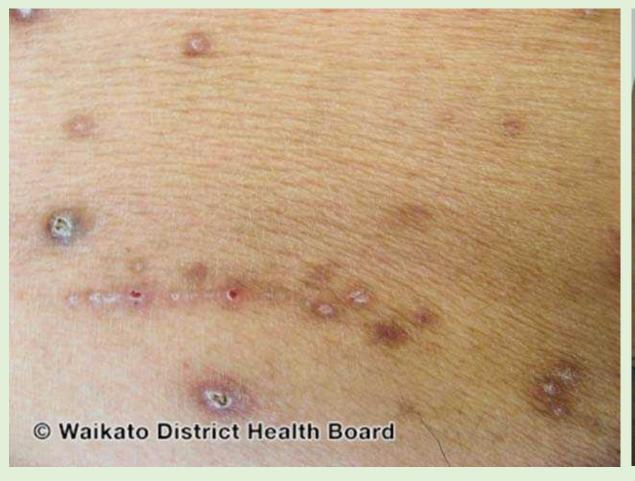

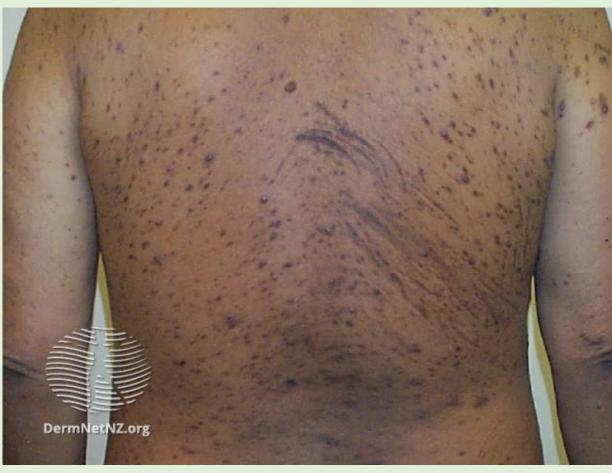

Calciphylaxis

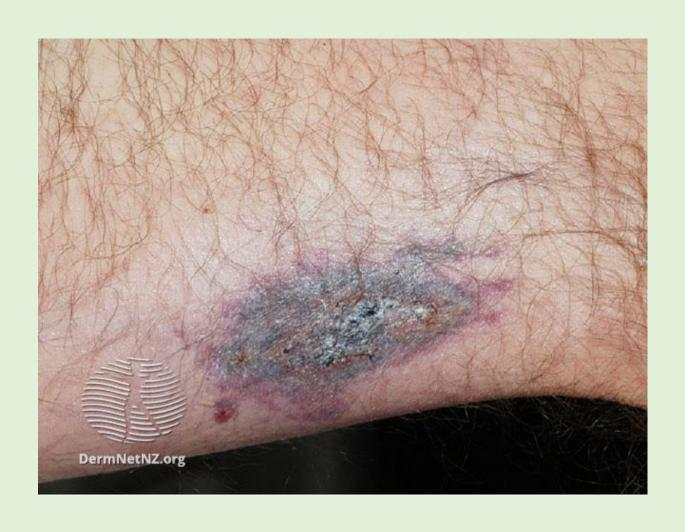

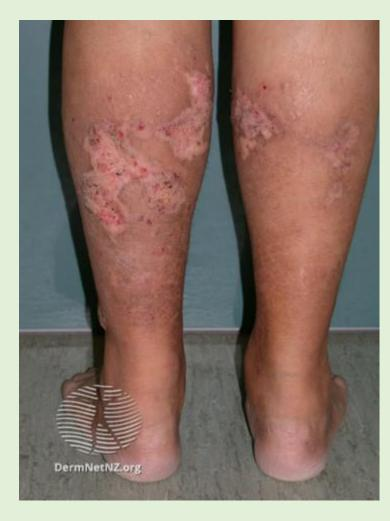

Gastrointestinal Disease

- Inflammatory bowel disease
- Celiac disease
- Peutz-Jeghers syndrome
- Liver disease

Ulcerative colitis

- Aphthous ulcers and erythema nodosum during exacerbations
- Pyoderma gangrenosum trauma induced necrotic violaceous ulcer that is painful, starts as a small pustule, papule or bullae and then the skin breaks down into the ulcer which deepens and widens rapidly, edge of ulcer is purple and undermined
- Pathergy test a skin prick test causing a papule, pustule or ulcer
- Swab and culture (although not usually bac)
- Neutrophilic inflammatory infiltrate
- Positive ANCA (antineutrophil cytoplasmic antibody)

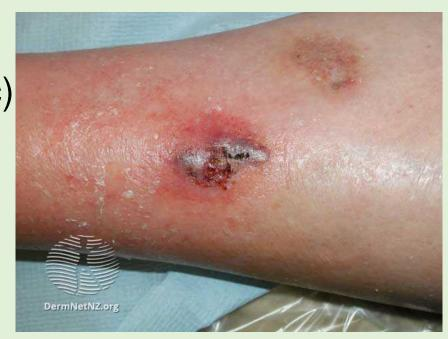

Pyoderma gangrenosum

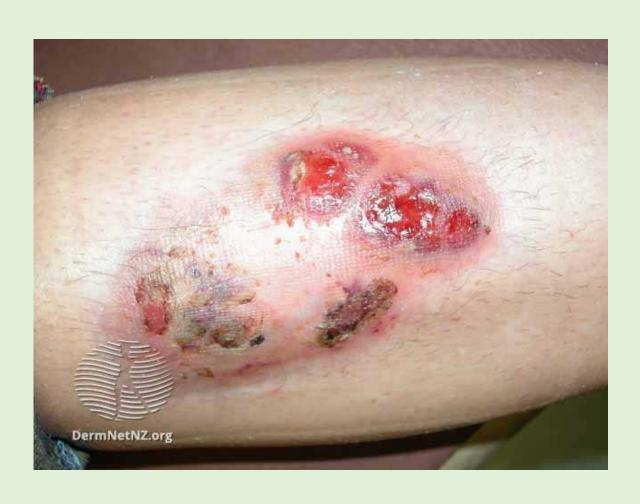

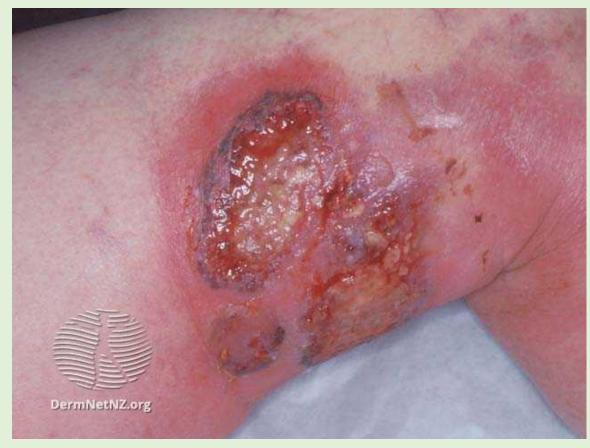

Crohn

- Aphthous ulcers
- Angular cheilitis
- Erythema nodosum
- Skin tags
- Perianal fissures and abscesses
- Sweet syndrome
- Small vessel vasculitis

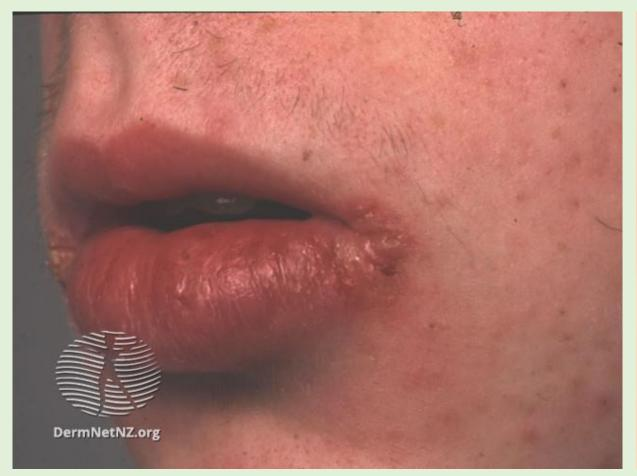

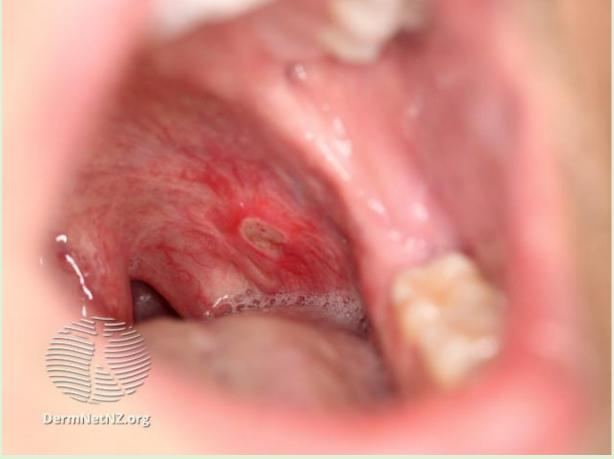

Sweet Syndrome Acute Febrile Neurophilic Dermatosis

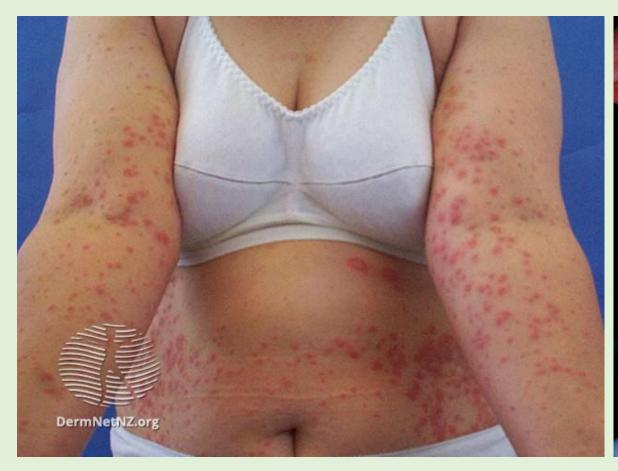

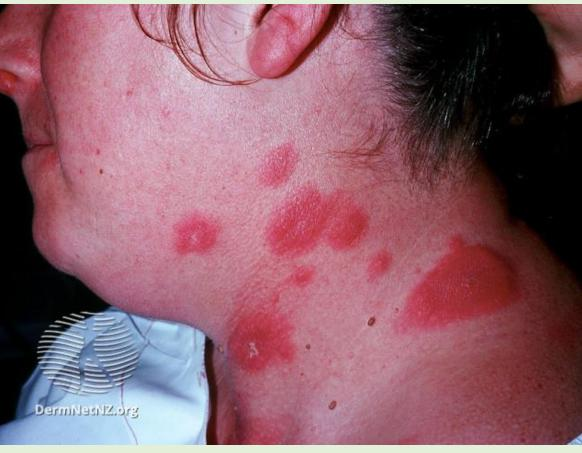

Celiac – Dermatitis herpetiformis

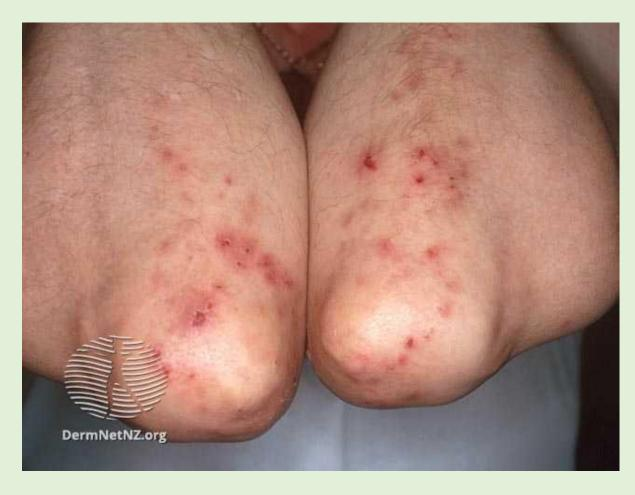

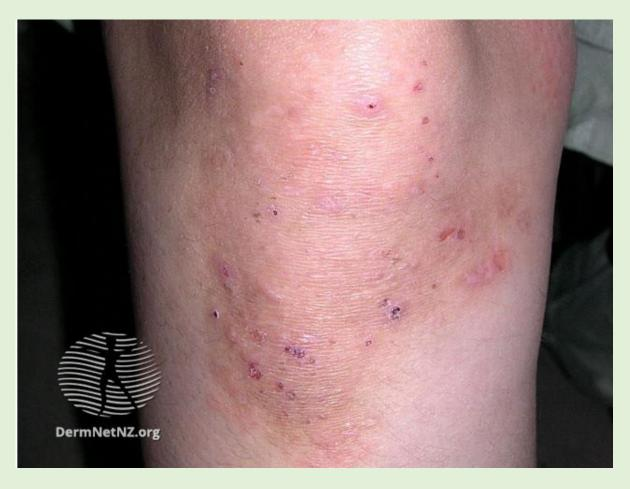

Peutz-Jeghers Syndrome

- Perioral melanotic freckles
 - Also gingiva, buccal and genital
- Gl polyps
- Early cancer risk
 - Colon, suodenum, pancreas, breast, thyroid, lung
- Abdominal pain, bleeding, intussusception
- Regular, frequent GI screening

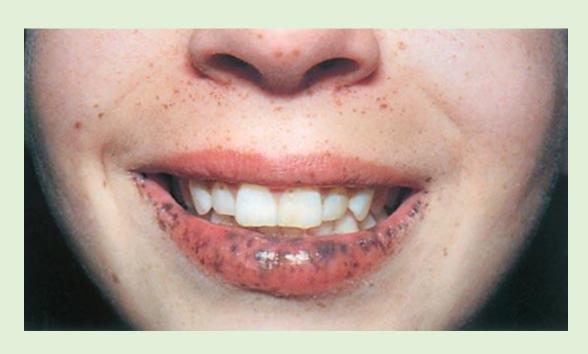

Lichen planus

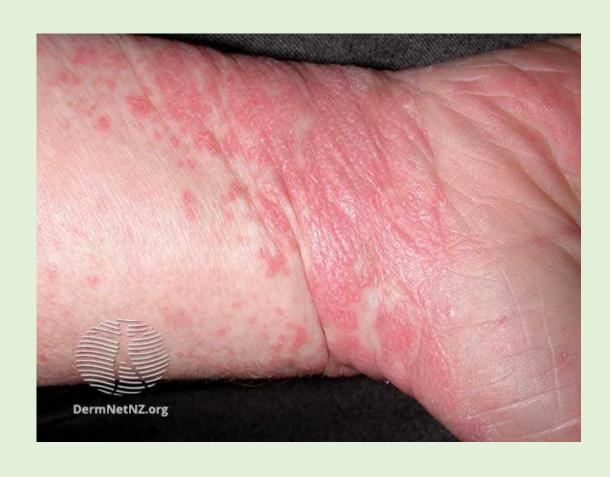

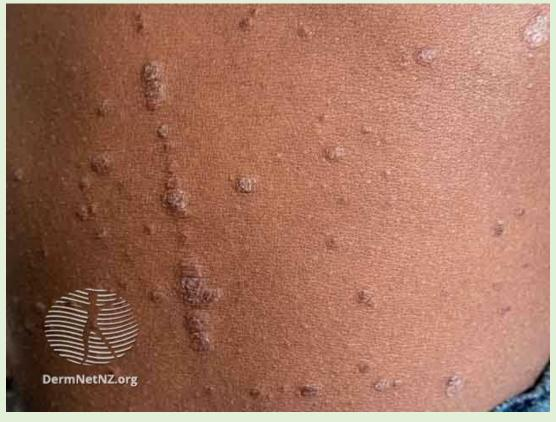

Neurologic System

- Seborrheic dermatitis
- Neurofibromatosis
- Sturge-Weber syndrome
- Psychogenic
 - OCD
 - Lichen simplex chronicus
 - Trichotillomania
 - Skin picking
 - Nail tick deformity

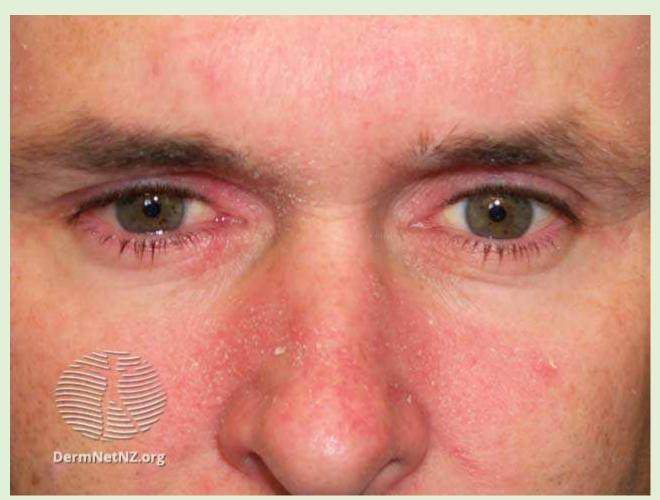

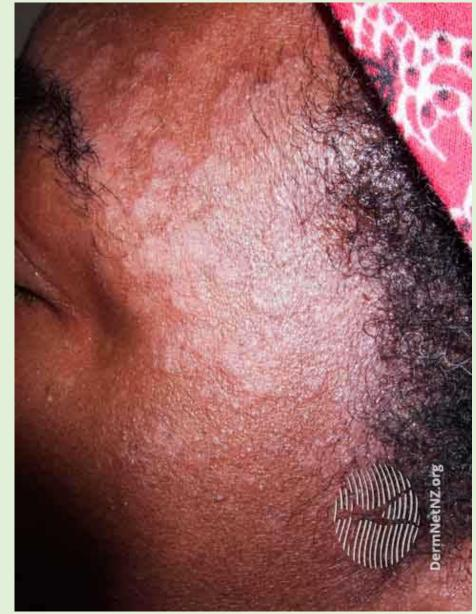

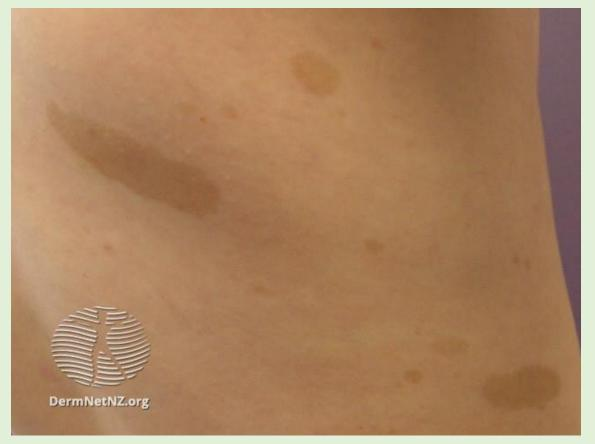

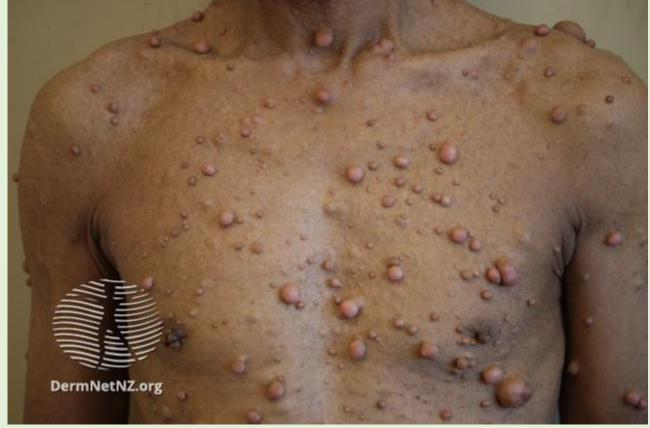

Encephalotrigeminal angiomatosis

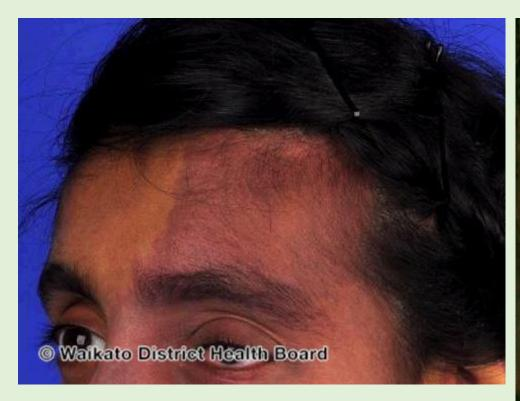

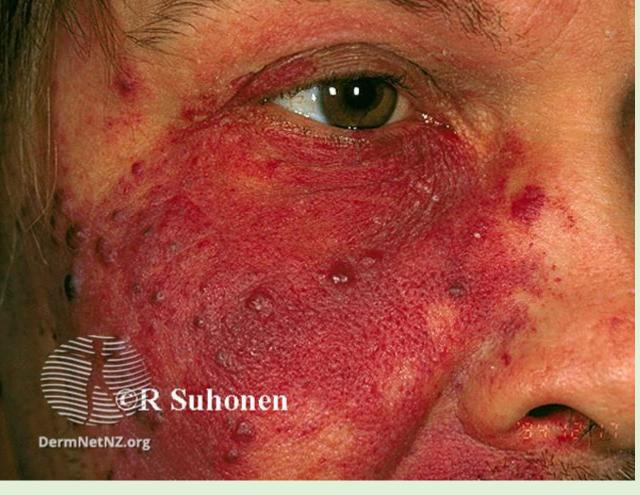

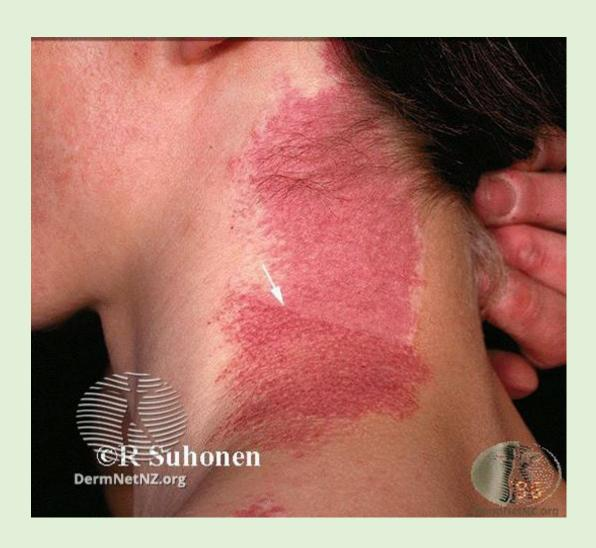

Skin Signs of Malignancy

- Sign of Leser-Trelat
- Acanthosis nigricans
- Scalp or skin metastases
- Hypertrichosis

Seborrheic keratoses

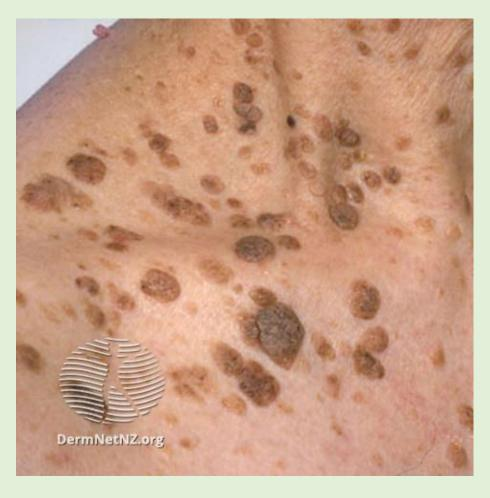

Tripe palms – variant of acanthosis nigricans

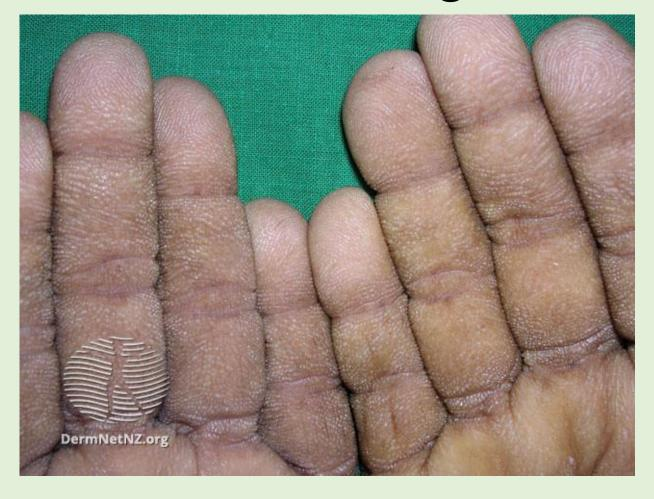

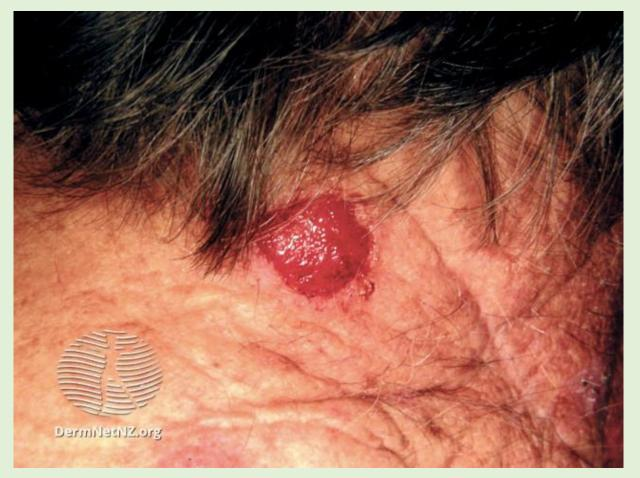

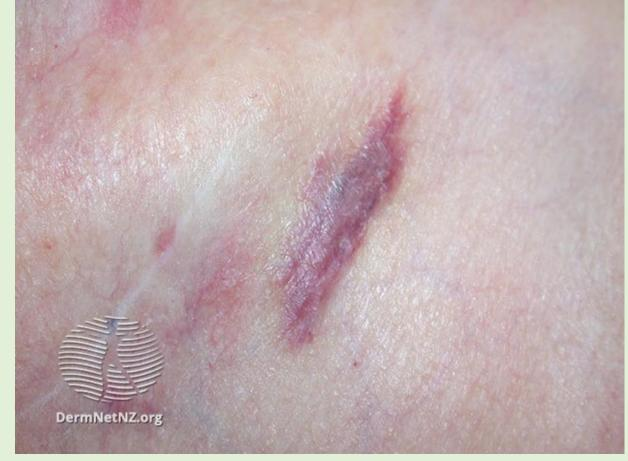

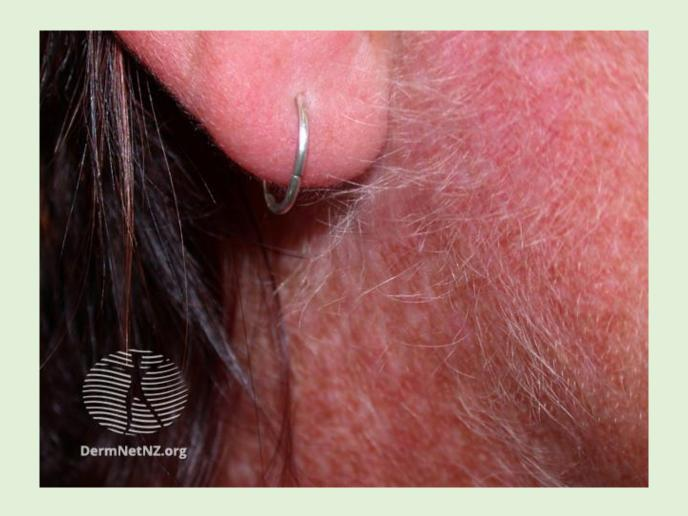

Pruritus

- Cholestasis
- Renal failure
- DM
- Sjogren
- Lymphoma
- Mastocytosis
- Polycythemia vera
- Hyperthyroidism, hyperparathyroidism
- Brain tumor
- Neuropathic itch
- Anxiety, depression prurigo nodularis

Cutaneous COVID-19

- Exanthema
- Vascular manifestations
- Acral popular eruption
- Urticarial eruption

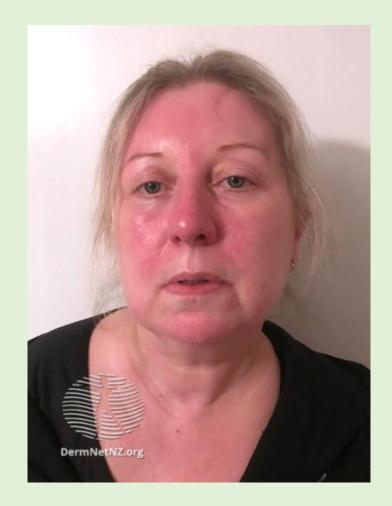

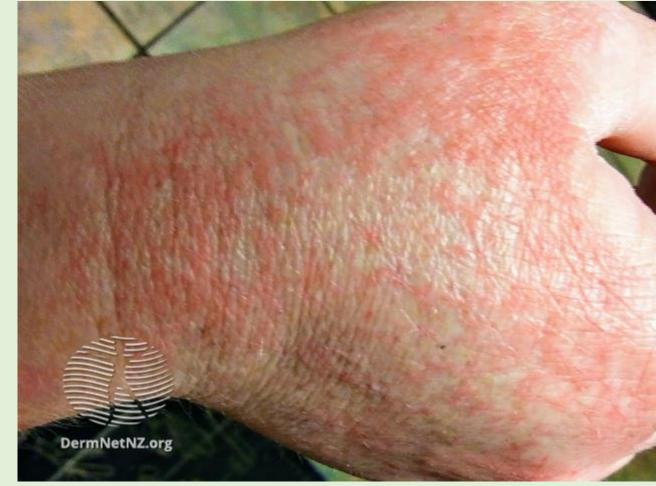

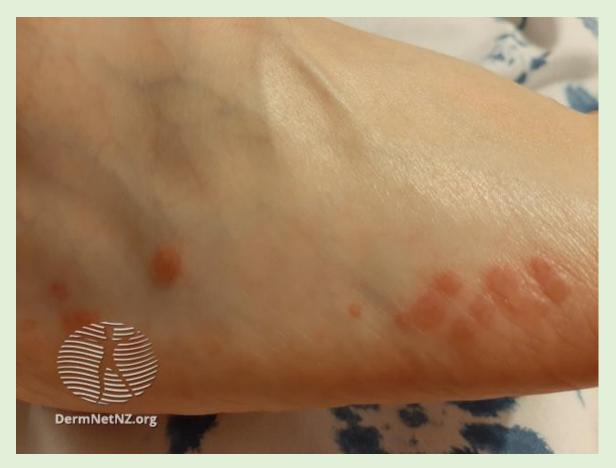

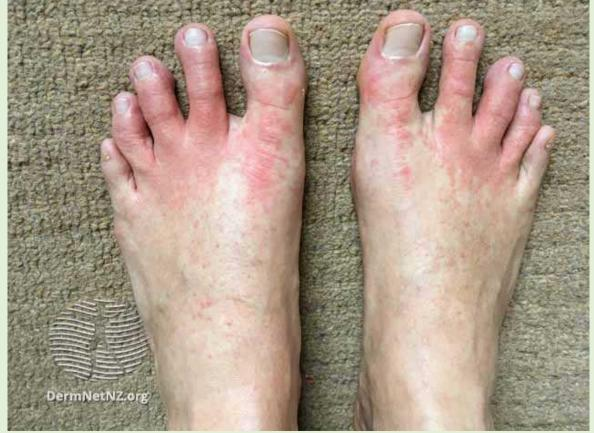

List at least 2 conditions associated with erythema nodosum.

List 2 skin findings associated with liver disease.

Calciphylaxis and perforating dermatosis are associated skin signs for which systemic condition?

References and Resources

- Sampaio AL, Bressan AL, Vasconcelos BN, Gripp AC. Skin manifestations associated with systemic diseases – Part I. An Bras Dermatol. 2021;96:655-71.
- Lee JM, de Souza GH, Marsillac PF, Gripp AC. Skin manifestations associated with systemic diseases — Part II. An Bras Dermatol. 2021;96:672-87.
- UpToDate, various topics. Accessed on 5/31/23 at http://uptodate.com.